

Nuclear Epidermal Growth Factor Receptor Overexpression as a Survival Predictor in Oral Squamous Cell Carcinoma

Tarle, Marko; Raguž, Marina; Muller, Danko; Lukšić, Ivica

Source / Izvornik: **International Journal of Molecular Sciences, 2023, 24**

Journal article, Published version

Rad u časopisu, Objavljena verzija rada (izdavačev PDF)

<https://doi.org/10.3390/ijms24065816>

Permanent link / Trajna poveznica: <https://um.nsk.hr/um:nbn:hr:105:495325>

Rights / Prava: [Attribution 4.0 International](#) / [Imenovanje 4.0 međunarodna](#)

Download date / Datum preuzimanja: **2025-04-02**



Repository / Repozitorij:

[Dr Med - University of Zagreb School of Medicine Digital Repository](#)





Article

Nuclear Epidermal Growth Factor Receptor Overexpression as a Survival Predictor in Oral Squamous Cell Carcinoma

Marko Tarle ^{1,2} , Marina Raguž ^{3,4}, Danko Muller ^{5,6} and Ivica Lukšić ^{1,6,*}

¹ Department of Maxillofacial Surgery, Dubrava University Hospital, 10000 Zagreb, Croatia; tarlemarko1@gmail.com

² School of Dental Medicine, University of Zagreb, Gundulićeva 5, 10000 Zagreb, Croatia

³ Department of Neurosurgery, Dubrava University Hospital, 10000 Zagreb, Croatia

⁴ School of Medicine, Catholic University of Croatia, 10000 Zagreb, Croatia

⁵ Department of Pathology and Cytology, Dubrava University Hospital, 10000 Zagreb, Croatia

⁶ School of Medicine, University of Zagreb, 10000 Zagreb, Croatia

* Correspondence: luksic@kbd.hr

Abstract: The aim of this study was to determine, by immunohistochemical methods, the expression of nEGFR and markers of cell proliferation (Ki-67), cell cycle (mEGFR, p53, cyclin D1), and tumor stem cells (ABCG2) in 59 pathohistological samples of healthy oral mucosa, 50 oral premalignant changes (leukoplakia and erythroplakia), and 52 oral squamous cell carcinomas (OSCC). An increase in the expression of mEGFR and nEGFR was found with the development of the disease ($p < 0.0001$). In the group of patients with leukoplakia and erythroplakia, we found a positive correlation between nEGFR and Ki67, p53, cyclin D1, and mEGFR, whereas in the group of patients with OSCC, we found a positive correlation between nEGFR and Ki67, mEGFR ($p < 0.05$). Tumors without perineural (PNI) invasion had a higher expression of p53 protein than tumors with PNI ($p = 0.02$). Patients with OSCC and overexpression of nEGFR had shorter overall survival ($p = 0.004$). The results of this study suggest a potentially important independent role of nEGFR in oral carcinogenesis.

Keywords: squamous cell carcinoma; oral cavity; biomarkers; nEGFR; immunocytochemistry



Citation: Tarle, M.; Raguž, M.; Muller, D.; Lukšić, I. Nuclear Epidermal Growth Factor Receptor Overexpression as a Survival Predictor in Oral Squamous Cell Carcinoma. *Int. J. Mol. Sci.* **2023**, *24*, 5816. <https://doi.org/10.3390/ijms24065816>

Academic Editor: Cheng-Chia Yu

Received: 26 February 2023

Revised: 14 March 2023

Accepted: 17 March 2023

Published: 18 March 2023



Copyright: © 2023 by the authors. Licensee MDPI, Basel, Switzerland. This article is an open access article distributed under the terms and conditions of the Creative Commons Attribution (CC BY) license (<https://creativecommons.org/licenses/by/4.0/>).

1. Introduction

Oral Squamous Cell Carcinoma (OSCC) is the most common malignant tumor of the head and neck. In Europe and the United States, it accounts for 2–3% of all malignancies [1]. In 2020, 377,713 people were diagnosed with lip cancer and OSCC worldwide, while 177,757 patients died, with a trend toward increasing numbers of patients under 50 years of age [2,3]. The large expansion of OSCC research and advances in diagnostic and therapeutic methods over the past 30 years have not resulted in a significant increase in the 5-year survival rate of patients, which is still about 55% [4]. Moreover, more than 40% of patients already have regional metastases at the time of disease diagnosis, and more than 60% of patients have tumors larger than 4 cm, indicating ineffective prevention of the disease. New strategies are needed to change the current uniform approach in treating all patients with the same clinical and pathohistologic features [5]. Treatment of patients should be based on proven biomarkers that provide the basis for individual differences in the genetic and biological behavior of tumors. Accumulation of mutations, chromosomal damage, and loss of cell control function result in histologic changes of normal oral epithelium into dysplasia, carcinoma in situ, and invasive OSCC [6]. Although the role of mEGFR in HNSCC is well established and numerous anti-EGFR drugs have been developed and are routinely used, poor response to therapy and resistance to therapy are frequently recorded, possibly due to the existence of nonclassical subcellular signaling of the Epidermal growth factor receptor (EGFR) pathway. Recent studies suggest that EGF, H₂O₂, UV radiation,

therapeutic agents, and ionizing radiation may cause translocation of EGFR to the nucleus, where nuclear EGFR (nEGFR) interacts with various transcription factors (cyclin D1, ABCG2/BCRP, Aurora kinase A, COX-2, gene regulator c-Myc, iNOS) and acts on the activation of numerous genes involved in cell proliferation, tumor progression, and DNA repair [7–10]. Available literature indicates that overexpression of nEGFR in ovarian, breast, oropharyngeal, laryngeal, and esophageal cancers negatively affects disease prognosis and resistance to radiotherapy and chemotherapy, whereas its role in oral malignancies has not yet been investigated [8,11–16]. The above only confirms the complexity and scope of the network of signaling pathways mediated by EGFR activation that play an important role in cancer progression. The aim of this study is to use immunohistochemical methods to determine the expression of nEGFR in healthy oral mucosa, premalignant changes of the oral cavity (leukoplakia and erythroplakia), and OSCC, and to determine its influence on disease progression and clinical outcome in patients with OSCC. In addition, we analyzed the expression of markers of cell proliferation (Ki-67), cell cycle (mEGFR, p53, cyclin D1), and tumor stem cells (ABCG2) in the subjects' samples, plus their correlation with nEGFR expression.

2. Results

We analyzed the expression of nEGFR and other observed biomarkers (Ki-67, p53, cyclin D1, mEGFR, ABCG2) by immunohistochemical methods in 161 subjects divided into three groups: 59 subjects with healthy oral mucosa, 50 patients with premalignant changes (31 leukoplakias and 19 erythroplakias), and 52 patients with OSCC in all TNM stages. The demographic data of the groups of subjects are shown in Table 1.

Table 1. Demographic data of subjects included in the study.

Group of Subjects	Age (Years)	Gender	Number of Subjects
Control group with healthy oral mucosa	56.56 ± 11.97	♂32 ♀27	59
	54.28 ± 12.22		
	52.7 ± 11.84		
Patients with premalignant changes	64.22 ± 14.35	♂23 ♀27	50
	64.6 ± 9.92		
	63.9 ± 17.46		
Patients with Oral squamous cell carcinoma	55 ± 10.91	♂35 ♀17	52
	56 ± 10.87		
	54 ± 11.22		

2.1. Results of Immunohistochemical Staining

2.1.1. Expression of Ki-67 in Healthy Oral Mucosa, Premalignant Changes, and Invasive Oral Squamous Cell Carcinoma

The percentage of the Ki-67 proliferation index in the studied groups ranged from 0% to 81% with a mean expression value of $15.51 \pm 14.87\%$. As expected, the percentage of Ki-67 proliferation index expression in the group of patients with OSCC is significantly higher (mean value $25.46 \pm 19.22\%$) than in the group with healthy oral mucosa (mean value $8.93 \pm 6.68\%$) and in the group of patients with premalignant changes ($13 \pm 10.99\%$). A statistically significant difference in the expression of the Ki-67 proliferation index was found between subjects with healthy oral mucosa and premalignant changes on the one hand and patients with OSCC on the other ($p = 0.000001$) (Figures 1 and 2).

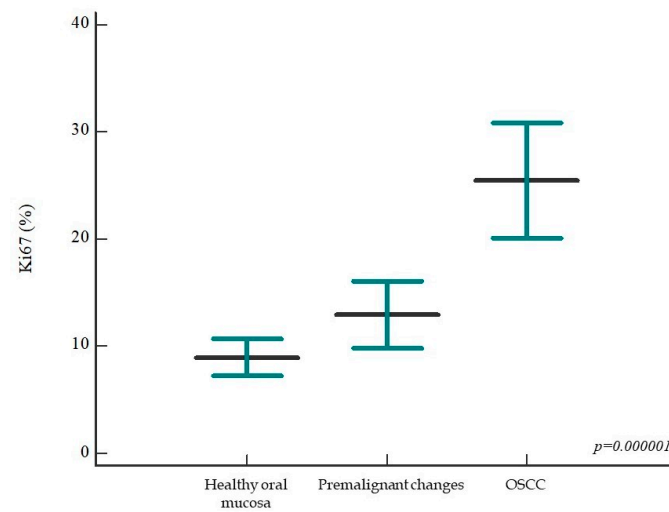

Figure 1. Percentage of Ki-67 proliferation index between analyzed patient groups. The percentage of Ki-67 proliferation index is significantly higher in the group of patients with OSCC than in individuals with healthy oral mucosa and premalignant changes ($p = 0.000001$); no statistically significant difference was found between the latter two groups. Horizontal lines indicate mean \pm standard deviation; p , significance level in graph ANOVA.

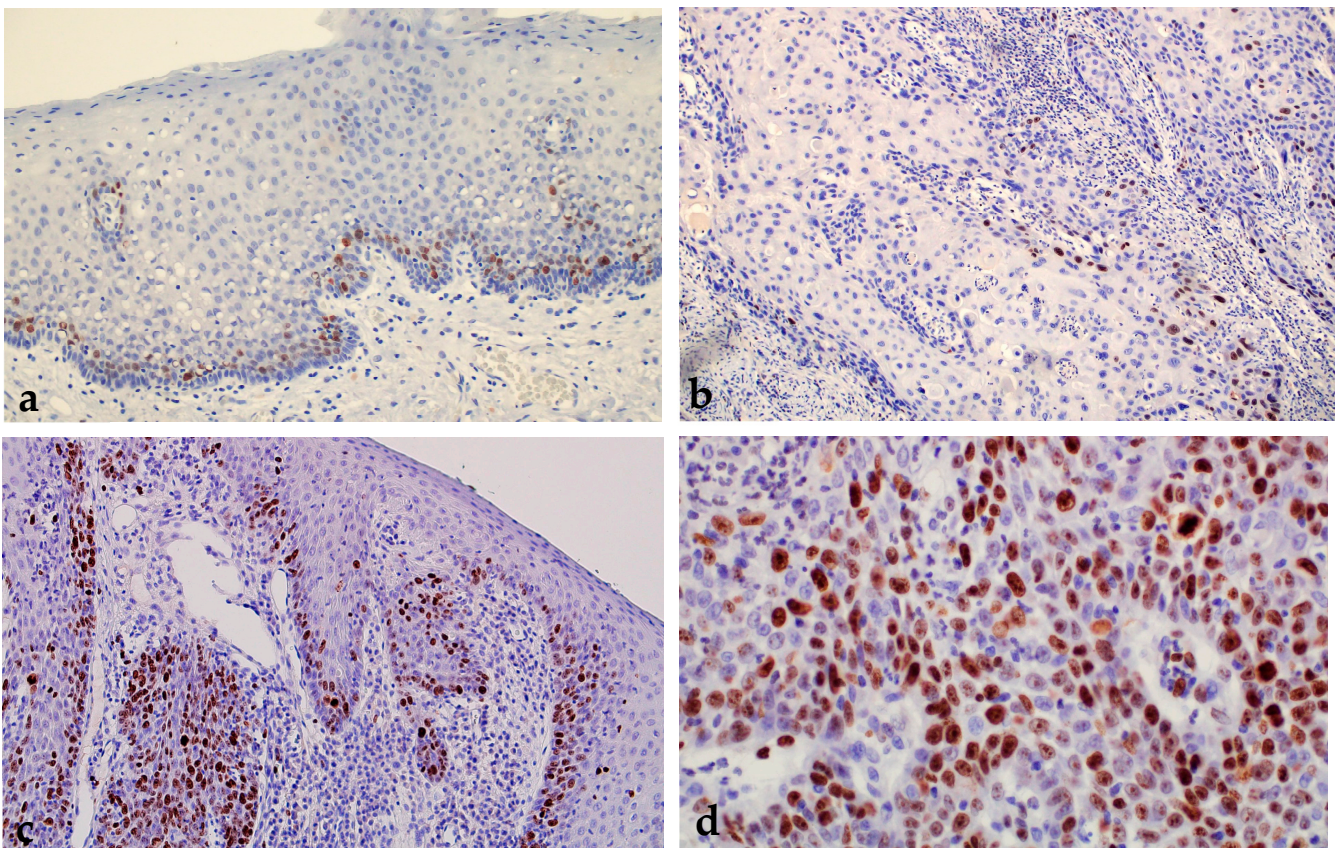

Figure 2. Oral erythroplakia with weak expression of Ki-67. Magnification 200 \times (a). OSCC showing a very low proliferation index. Magnification 100 \times (b). Immunohistochemical expression of Ki-67 in oral leukoplakia with moderate proliferation activity. Magnification 100 \times (c). OSCC with high proliferation activity with expression of Ki-67 in more than 30% of nuclei. Magnification 400 \times (d).

In the group of patients with premalignant changes, when comparing the percentage of Ki-67 proliferation index in relation to the presence of oral epithelial dysplasias, a

statistically significant higher percentage of Ki-67 proliferation index was observed in the subgroup of high-grade dysplasias (median 18.87% with a range of 6% to 30.5%) compared with low-grade dysplasias (median 10.34% with a range of 1 to 20.6%) ($p = 0.005$).

2.1.2. Expression of p53 in Healthy Oral Mucosa, Premalignant Changes, and Invasive Oral Squamous Cell Carcinoma

When analyzing the expression of p53 protein, we found a statistically significant higher expression of the tested protein in the group of patients with premalignant changes and OSCC compared with the control group; also, a statistically significant difference was found between all analyzed groups ($p < 0.000001$) (Figures 3 and 4). When comparing the percentage of p53 protein expression in the dysplasia group by subgroup, no statistically significant difference was found ($p = 0.11$).

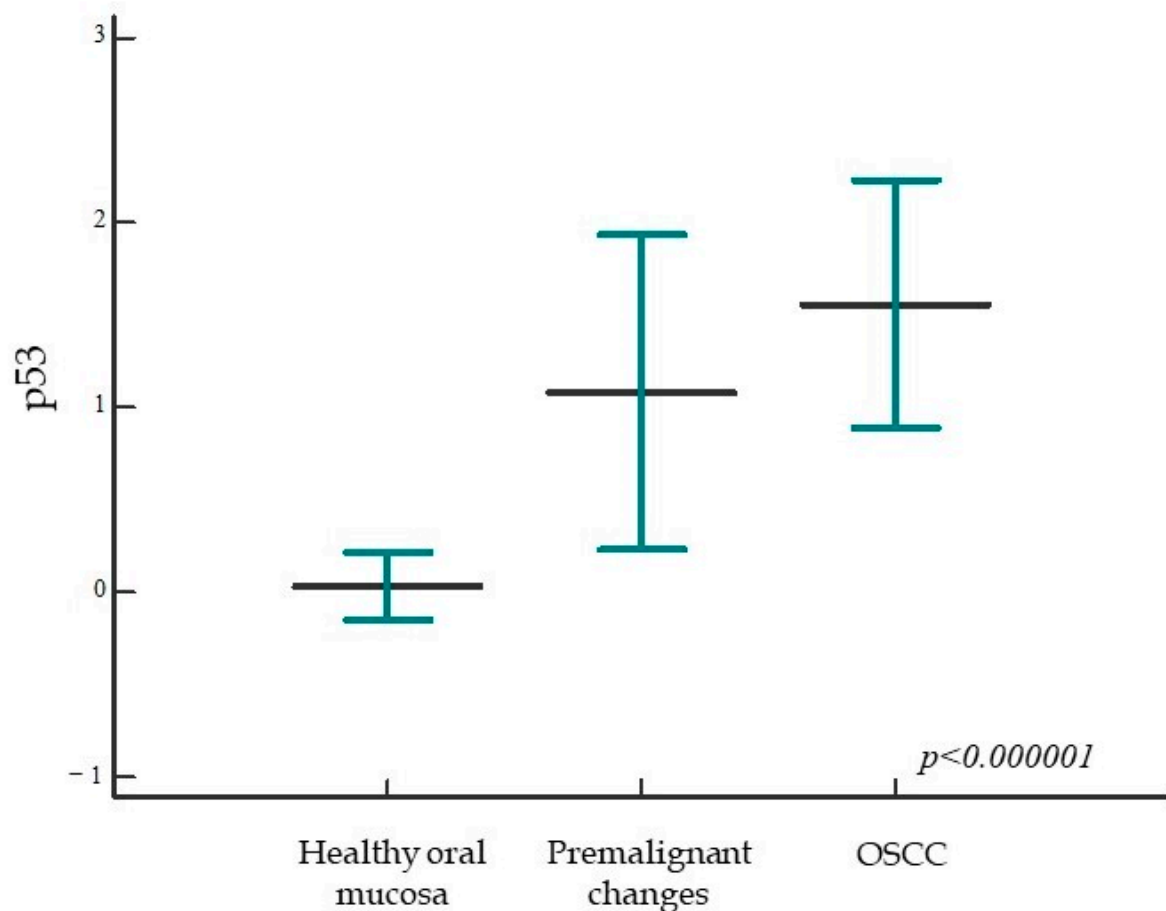

Figure 3. Expression of p53 protein in the studied groups. The percentage of p53 protein expression is significantly higher in the group of patients with premalignant changes and OSCC compared with subjects with healthy oral mucosa; moreover, a statistically significant difference was found between all studied groups ($p < 0.000001$). Horizontal lines indicate mean \pm standard deviation; p , significance level is marked in Kruskal–Wallis graph.

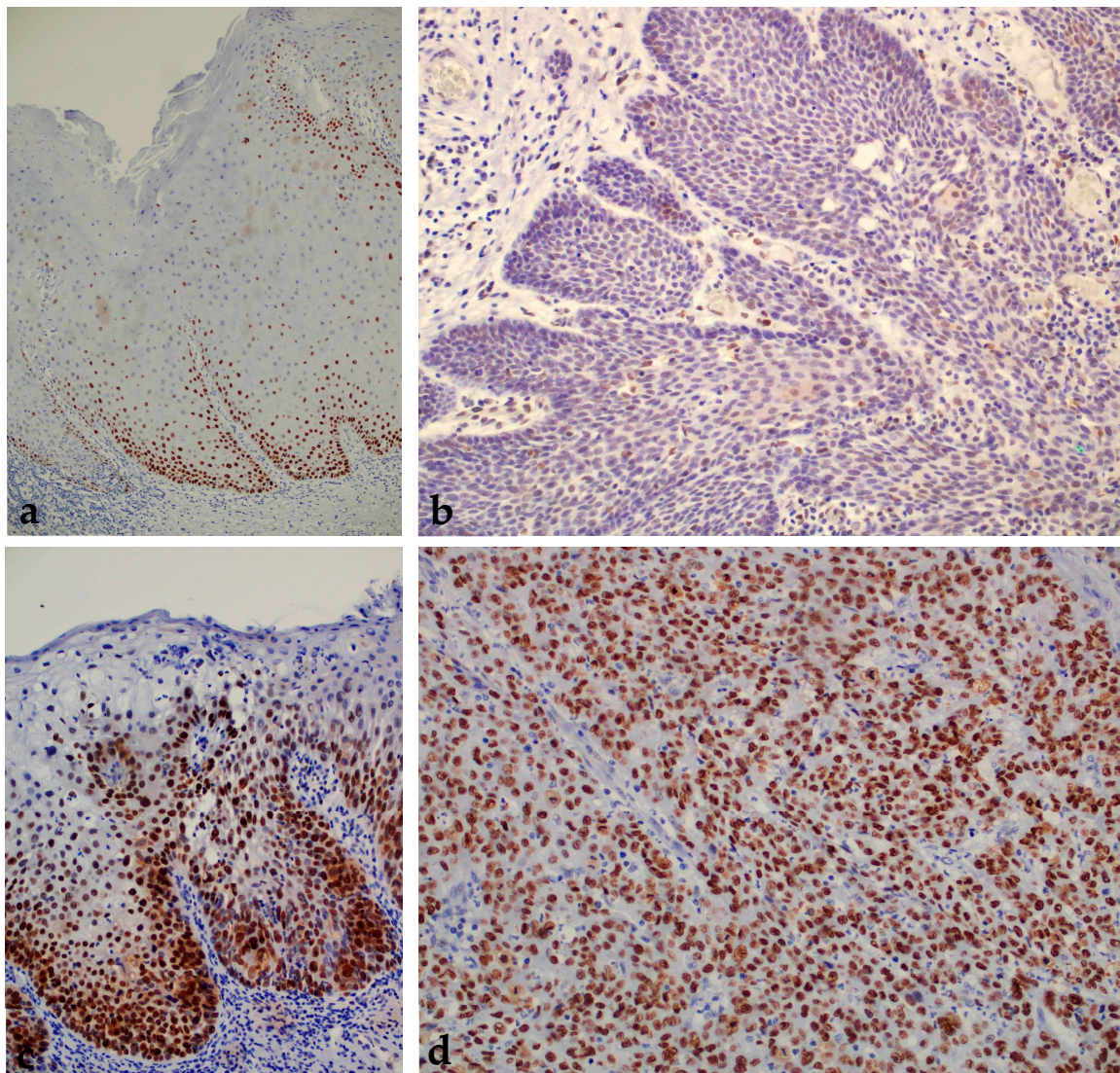

Figure 4. Moderate expression of p53 protein in oral leukoplakia according to the Allred scoring system (+). Magnification 100× (a). OSCC showing moderate p53 protein immunoreactivity according to the Allred scoring system (+). Magnification 200× (b). Oral erythroplakia with severe dysplasia and strong p53 protein expression in the dysplastic part of the affected epithelium according to the Allred scoring system (++). Magnification 200× (c). Strong immunohistochemical expression of p53 in OSCC according to the Allred scoring system (++). Magnification 200× (d).

2.1.3. Expression of Cyclin D1 in Healthy Oral Mucosa, Premalignant Changes, and Invasive Oral Squamous Cell Carcinoma

Analyzing the expression of cyclin D1, we found a statistically significant higher expression of the tested protein in the group of patients with premalignant changes and invasive OSCC compared to subjects with healthy oral mucosa; moreover, a statistically significant difference was found between all analyzed groups ($p < 0.000001$) (Figures 5 and 6). When comparing the percentage of cyclin D1 expression in the dysplasia group by sub-groups, no statistically significant difference was found ($p = 0.18$).

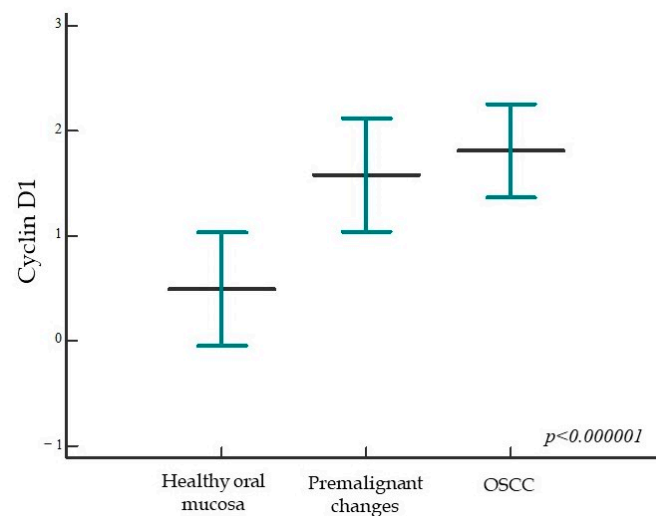

Figure 5. Cyclin D1 protein expression in the studied groups. The percentage of cyclin D1 protein expression is significantly higher in the group of patients with premalignant changes and OSCC compared with subjects with healthy oral mucosa; moreover, a statistically significant difference was found between all studied groups ($p < 0.000001$). Horizontal lines show mean \pm standard deviation; p , significance level is marked on Kruskal–Wallis graph.

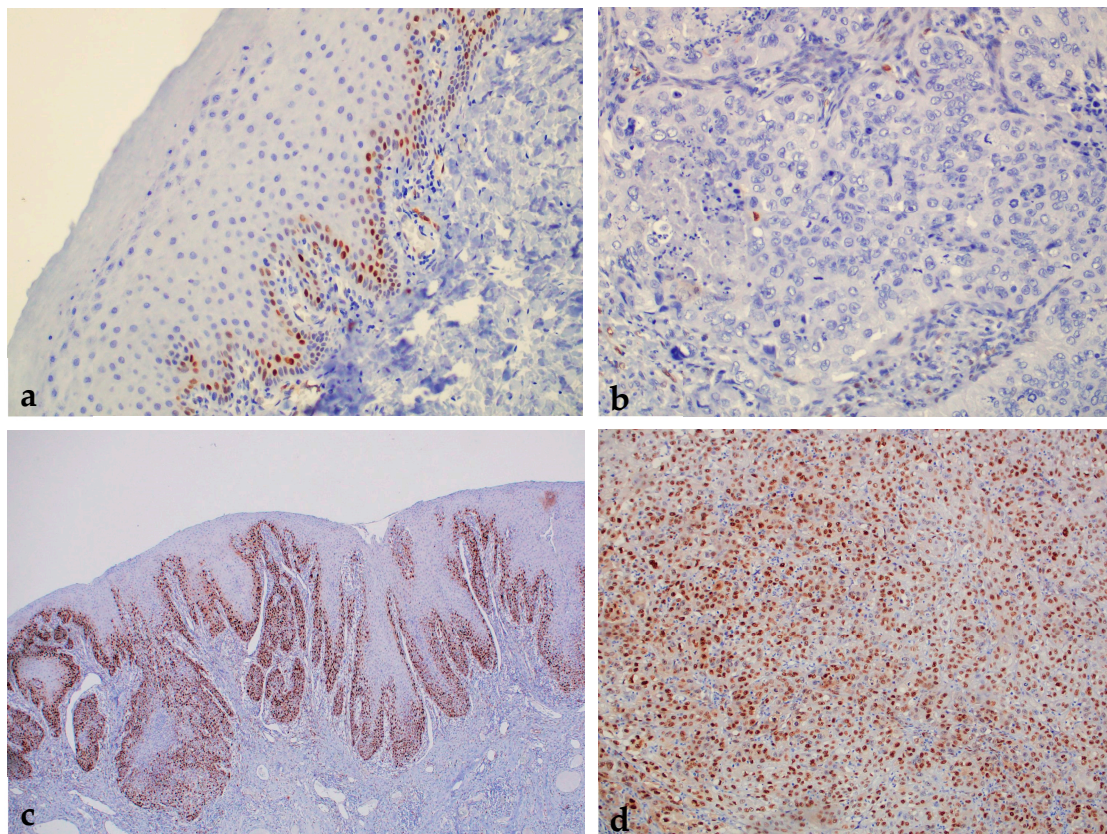

Figure 6. Oral leukoplakia with weak cyclin D1 protein expression according to the Allred scoring system (0). Magnification (a). OSCC without immunohistochemical expression of cyclin D1 according to the Allred scoring system (0). Magnification 200 \times (b). Strong immunohistochemical expression of cyclin D1 in oral leukoplakia with moderate dysplasia according to the Allred scoring system (++) . Magnification 100 \times (c). OSCC with strong expression of cyclin D1 according to the Allred scoring system (++) . Magnification 100 \times (d).

2.1.4. ABCG2 Expression in Healthy Oral Mucosa, Premalignant Changes, and Invasive Oral Squamous Cell Carcinoma

Analyzing the expression of ABCG2, we found a statistically significant higher expression of the tested protein in the group of patients with premalignant changes and OSCC compared to subjects with healthy oral mucosa; moreover, a statistically significant difference was found between all analyzed groups ($p < 0.000001$) (Figures 7 and 8). When comparing the percentage of ABCG2 expression in the group of dysplasias by subgroups, a statistically significant difference was found, i.e., ABCG2 expression is stronger in higher grade dysplasias ($p = 0.02$).

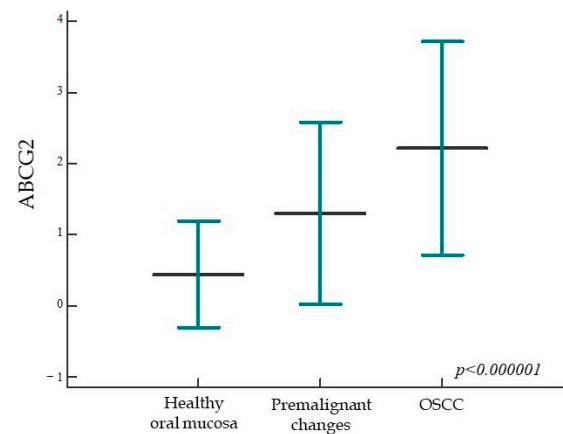

Figure 7. ABCG2 protein expression in the studied groups. The percentage of ABCG2 expression is significantly higher in the group of patients with premalignant changes and OSCC compared to subjects with healthy oral mucosa; moreover, a statistically significant difference was found between all studied groups ($p < 0.000001$). Horizontal lines indicate mean \pm standard deviation; p , significance level is marked on Kruskal-Wallis graph.

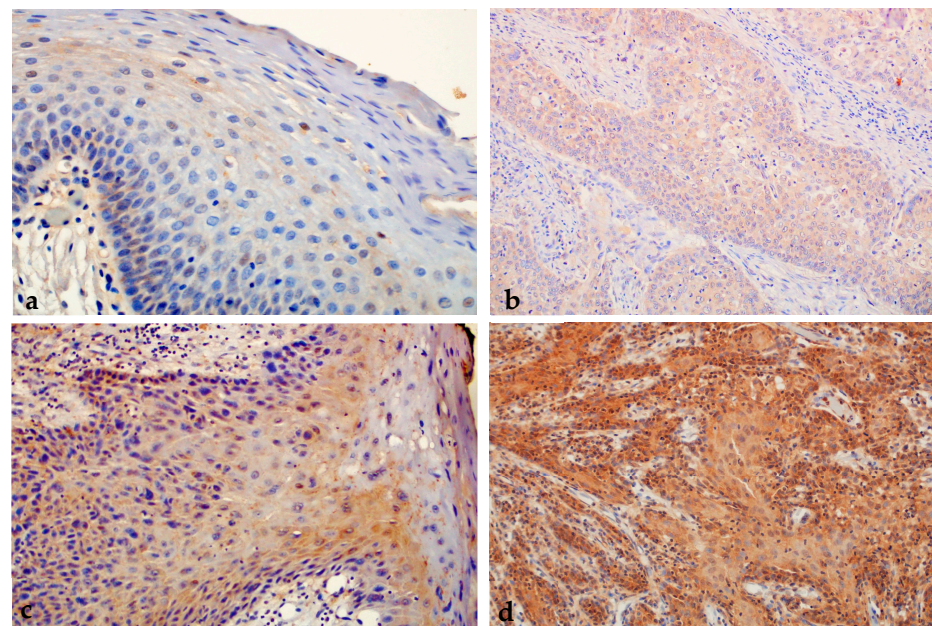

Figure 8. Moderate immunohistochemical expression of ABCG2 (++) in untransformed oral leukoplakia. Magnification 400 \times (a). Moderate immunohistochemical expression of ABCG2 (++) in OSCC. Magnification 200 \times (b). Strong immunohistochemical expression of ABCG2 (+++) in malignant transformed oral erythroplakia with severe epithelial dysplasia. Magnification 200 \times (c). Strong immunohistochemical expression of ABCG2 (+++) in OSCC. Magnification 200 \times (d).

2.1.5. Expression of nEGFR and mEGFR in Healthy Oral Mucosa, Premalignant Changes, and Invasive Oral Squamous Cell Carcinoma

In the control group, most samples (53/59) showed negative nEGFR expression (0), only 6 samples showed weaker expression of nEGFR (+), and moderate or strong expression (++/+++) was not found in any sample. Expression of mEGFR in the same group showed negative expression (0) in the largest number of samples (37/59), whereas weak expression of mEGFR (+) was present in 15 samples. Moderate expression of mEGFR (++) was detected in a smaller number of samples (7/59), while strong expression of mEGFR (+++) was not found in any sample (Figures 9–11).

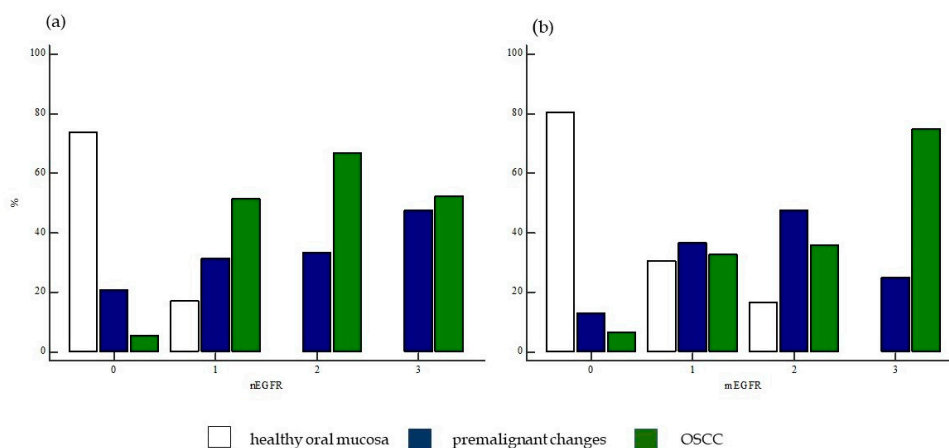

Figure 9. Expression of nEGFR and mEGFR between the studied groups of subjects. Comparisons of the expression of (a) nEGFR and (b) mEGFR between the groups of subjects analyzed showed statistical significance ($\chi^2 = 85.96, p < 0.0001$; $\chi^2 = 70.40, p < 0.0001$). Legend: nEGFR—nuclear EGFR; mEGFR—membrane EGFR; 0—negative, 1—weak expression, 2—moderate expression, 3—strong expression.

In the group of subjects with premalignant changes, a smaller number of samples (6/50) showed negative nEGFR (0), whereas the majority of subjects showed weak expression of nEGFR (+) (18/50) or moderate expression (++) (20/50). A smaller number of samples (6/50) showed strong expression of nEGFR (+++). Analysis of mEGFR revealed negative expression (0) in the majority of subjects (15/50), weak expression (+) in some subjects (11/50), and moderate expression (++) in a small number of subjects (4/50). Strong expression (+++) of mEGFR was detected in most samples (20/50) (Figures 9–11).

The strongest expression of both nEGFR and mEGFR was observed in the group of subjects with OSCC; nEGFR was moderately to strongly expressed in 30/50 samples (++/+++), and 22 samples had negative or weak expression (0/+). In 33/52 samples, mEGFR was moderately to strongly expressed (++/+++), and in 19 samples, expression was weak or negative (0/+) (Figures 9–11).

Comparisons of nEGFR and mEGFR expression between the groups of subjects analyzed showed statistical significance ($\chi^2 = 85.96, p < 0.0001$; $\chi^2 = 70.40, p < 0.0001$).

When the frequency of nEGFR expression was compared between the studied groups, a statistically significant difference was found in the expression of nEGFR in the different groups. The frequency of moderate (++) and strong nEGFR expression (+++) was significantly higher in the group of patients with OSCC and premalignant changes than in the group of healthy subjects ($\chi^2 = 49.85, p < 0.0001$). A difference in the expression of mEGFR was also observed in the different patient groups, with a significantly higher frequency of moderate (++) and strong expression of mEGFR (+++) in the group of patients with OSCC and premalignant changes compared with the group of healthy controls. ($\chi^2 = 34.05, p < 0.0001$) (Figure 12).

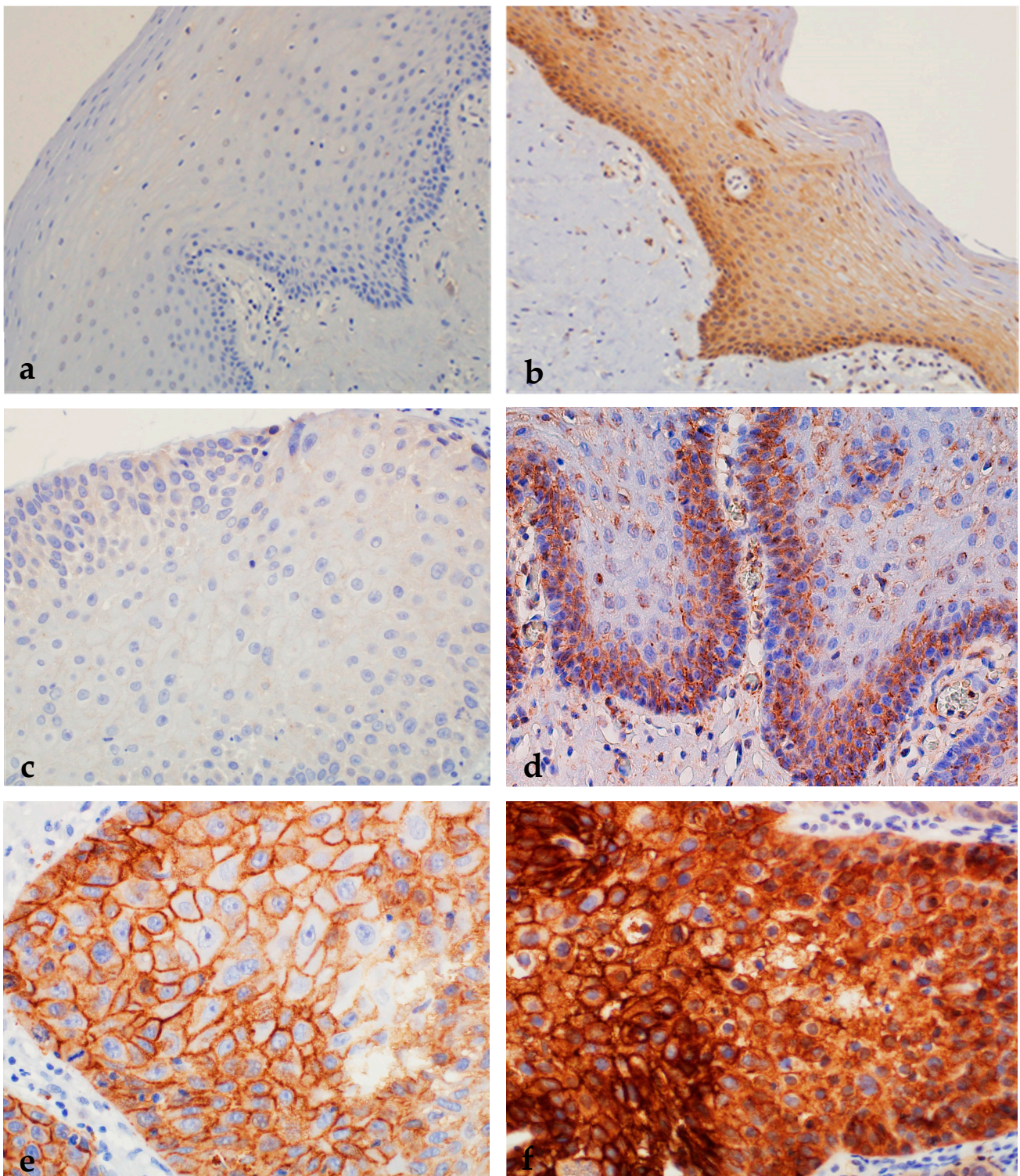

Figure 10. Immunohistochemical expression of mEGFR in healthy oral mucosa, oral pre-malignant changes, and OSCCs. (a) Negative expression of EGFR on the membrane of oral epithelium. (b) Moderate complete membrane staining of EGFR in oral mucosa (++). Magnification 200 \times . (c) Incomplete membrane staining of EGFR in more than 10% of cells in oral leukoplakia (+). (d) Moderate complete membrane staining of EGFR in oral leukoplakia (++). Magnification 400 \times . (e) Moderate complete membrane staining of EGFR in more than 10% of cells in OSCC (++). (f) Strong complete membrane staining in more than 10% of cells in OSCC (+++). Magnification 400 \times .

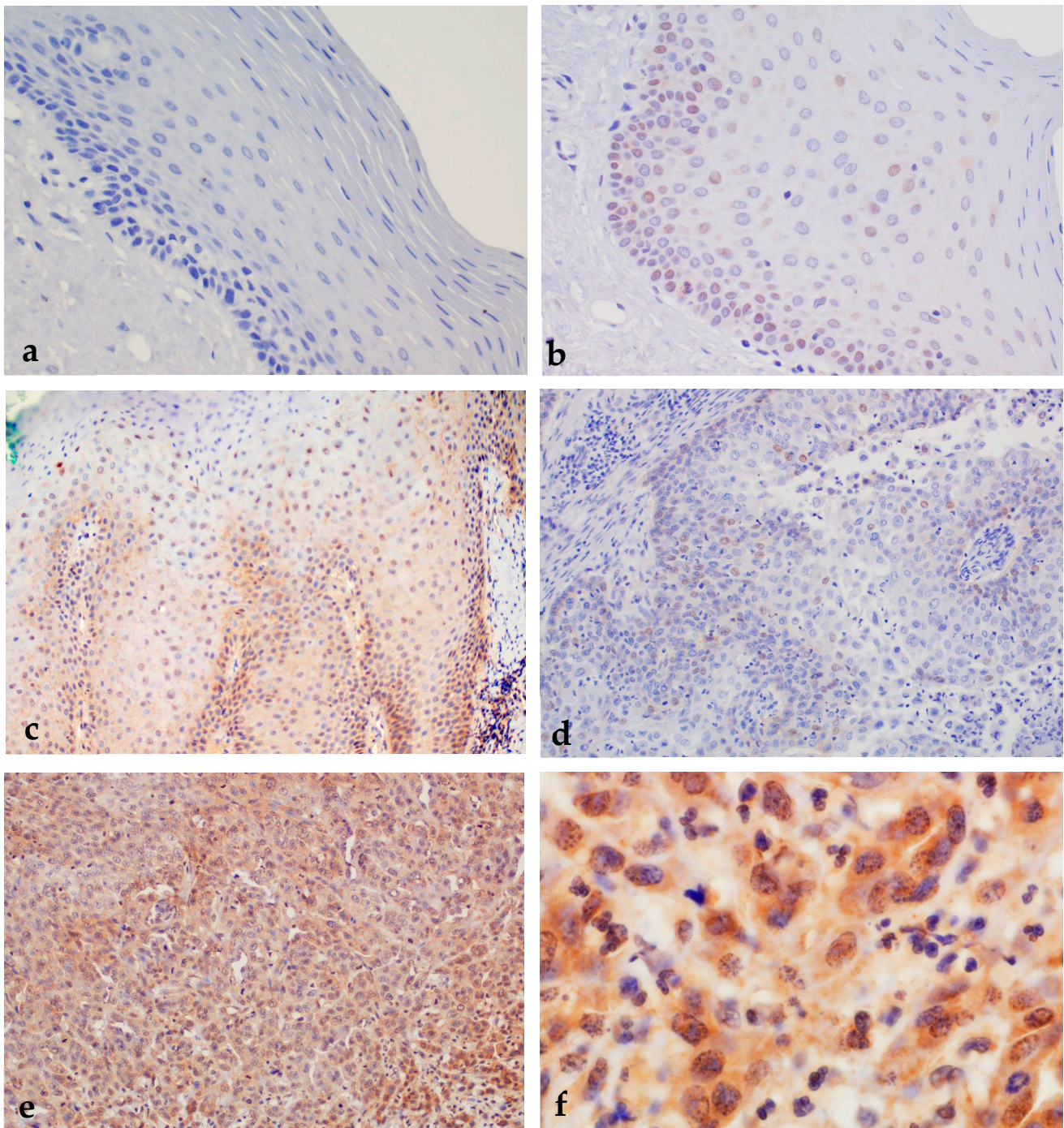

Figure 11. Immunohistochemical expression of nEGFR in healthy oral mucosa, oral premalignant changes, and OSCCs. (a) Negative immunohistochemical expression of nEGFR in healthy oral mucosa. Magnification 200 \times . (b) Oral leukoplakia with moderate dysplasia and weak expression of nuclear EGFR (+). Magnification 400 \times . (c) Oral erythroplakia with moderate expression of nuclear EGFR (++) . Magnification 200 \times . (d) Weak expression of nEGFR in well-differentiated OSCC (+). (e) Strong nuclear staining for nEGFR in more than 35% of cells in moderately differentiated OSCC (+++). Magnification 200 \times . (f) Strong immunohistochemical staining for nEGFR in the nucleus and moderate staining for EGFR in the cytoplasm of OSCC. Magnification 1000 \times .

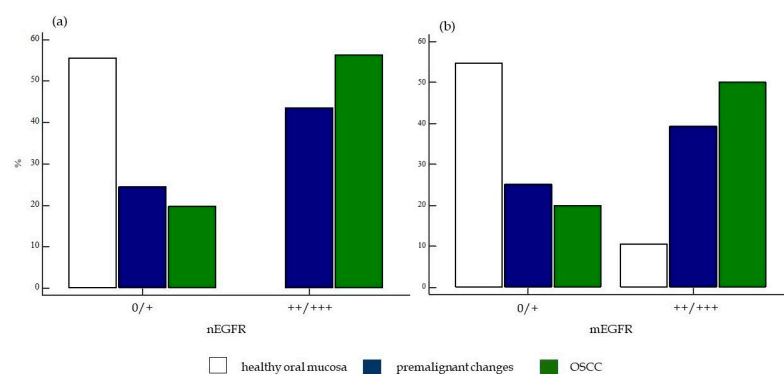

Figure 12. Presentation of the difference between weak and strong expression of nEGFR and mEGFR between the studied groups of subjects. Comparison of weak and strong expression of (a) nEGFR and (b) mEGFR between the analyzed groups of subjects revealed statistical significance ($\chi^2 = 49.85$, $p < 0.0001$; $\chi^2 = 34.05$, $p < 0.0001$). Legend: nEGFR—nuclear EGFR; mEGFR—membrane EGFR; 0—negative and weak expression, 1—moderate and strong expression.

2.1.6. Correlation of nEGFR Expression with mEGFR and Markers of Cell Cycle, Cell Proliferation, and Tumor Stem Cells in Healthy Oral Mucosa, Premalignant Changes, and Invasive Oral Squamous Cell Carcinoma

In the group of healthy subjects, the correlation of expression between the tested markers did not show statistically significant results, which are therefore not shown.

In the group of patients with premalignant changes, a statistically significant positive correlation was observed between nEGFR and Ki-67 ($\rho = 0.45$, $p = 0.001$), p53 ($\rho = 0.50$, $p = 0.0002$), cyclin D1 ($\rho = 0.42$, $p = 0.002$), mEGFR ($\rho = 0.54$, $p < 0.0001$) and ABCG2 ($\rho = 0.42$, $p = 0.002$). A statistically significant correlation was observed between mEGFR and Ki-67 ($\rho = 0.51$, $p = 0.0002$), p53 ($\rho = 0.50$, $p = 0.0002$), nEGFR ($\rho = 0.54$, $p < 0.0001$), cyclin D1 ($\rho = 0.38$, $p = 0.005$), and ABCG2 ($\rho = 0.49$, $p = 0.0003$).

In the group of patients with premalignant changes, a statistically significant positive correlation between the degree of dysplasia and nEGFR ($\rho = 0.60$, $p < 0.0001$), Ki-67 ($\rho = 0.42$, $p = 0.002$), p53 ($\rho = 0.50$, $p = 0.0002$), cyclin D1 ($\rho = 0.35$, $p = 0.01$), mEGFR ($\rho = 0.53$, $p = 0.0001$) was also detected, while ABCG2 showed no significant correlation ($\rho = 0.24$, $p = 0.10$).

Considering the association of nEGFR with cell analyzed markers in the OSCC group, a statistically significant positive correlation was observed between nEGFR and Ki-67 ($\rho = 0.31$, $p = 0.002$), p53 ($\rho = 0.30$, $p = 0.03$), and mEGFR ($\rho = 0.31$, $p = 0.02$), while the correlation with cyclin D1 ($\rho = 0.20$, $p = 0.16$) and ABCG2 ($\rho = 0.21$, $p = 0.12$) was not observed. A statistically significant correlation was observed between mEGFR and Ki-67 ($\rho = 0.34$, $p = 0.01$), p53 ($\rho = 0.37$, $p = 0.006$), and nEGFR ($\rho = 0.31$, $p = 0.02$), while the correlation with cyclin D1 ($\rho = 0.07$, $p = 0.62$) and ABCG2 ($\rho = -0.18$, $p = 0.19$) was not observed.

2.1.7. Association of Protein Expression of nEGFR and mEGFR and of Ki-67, p53, Cyclin D1, and ABCG2 with Clinicopathologic Parameters in Invasive Oral Squamous Cell Carcinoma

We analyzed the risk factors of alcohol and smoking, TNM stage of tumor, tumor localization, regional metastases, number of positive lymph nodes, histologic grade, lymphovascular invasion, perineural invasion (PNI), extranodal extension (ENE), margins, comorbidities, disease progression, HPV status, occurrence of another primary tumor, and death from the primary disease or another disease (Table 2). Statistical significance was found in the analysis of tumor sites in which expression of nEGFR and mEGFR was observed. No statistically significant difference was observed in the expression of nEGFR and mEGFR in relation to the other listed clinical data and pathohistological characteristics of the tumor. In the studied group of samples, the average tumor thickness was 7.5 ± 6.86 mm and the tumor size was 2.9 ± 1.39 cm.

Table 2. Associations of expression of investigated molecular biomarkers with clinical data and pathohistological features of tumors.

Molecular Biomarker	Ki-67		p53		Cyclin D1		ABCG2		nEGFR		mEGFR	
	≤30%	> 30%	0/+	++	0/+	++	0/+	++/+++	0/+	++/+++	0/+	++/+++
Subject number	n = 30	n = 22	n = 9	n = 43	n = 9	n = 43	n = 9	n = 43	n = 22	n = 30	n = 19	n = 33
harmful habits												
none	0	8	3	9	3	10	4	9	7	8	6	7
alcohol abuse	18	15	9	25	3	16	4	15	8	11	6	13
smoking	8	17	8	22	6	33	5	34	17	22	13	26
both factors	8	15	8	22	2	15	3	14	8	11	6	13
TNM disease stage												
I	9	5	4	10	2	12	4	10	2	12	4	10
II	7	5	4	8	2	10	3	9	8	4	5	7
III	6	4	1	9	1	9	0	10	4	6	3	7
IV A	5	7	7	5	4	8	2	10	5	7	5	7
IV B	3	1	2	2	0	4	0	4	3	1	2	2
IV C	0	0	0	0	0	0	0	0	0	0	0	0
histological tumor grade												
1	18	10	9	19	6	22	6	22	14	14	10	16
2	10	10	7	13	3	17	3	17	6	14	6	14
3	2	2	2	2	0	4	0	4	2	2	3	1
lymphovascular invasion												
absent	24	16	14	26	7	33	9	31	18	22	15	25
present	6	6	4	8	2	10	0	12	4	8	4	8
perineural invasion												
absent	16	12	9	19	6	22	8	20	12	16	10	18
present	14	10	9	15	3	21	1	26	10	14	9	15
extranodal extension												

$$\chi^2 = 0.359, p = 0.55$$

$$\chi^2 = 1.46, p = 0.48$$

$$\chi^2 = 2.20, p = 0.33$$

$$\chi^2 = 0.28, p = 0.59$$

$$\chi^2 = 9.71, p = 0.002$$

$$\chi^2 = 1.85, p = 0.60$$

$$\chi^2 = 2.02, p = 0.73$$

$$\chi^2 = 9.76, p = 0.28$$

$$\chi^2 = 5.48, p = 0.70$$

$$\chi^2 = 4.67, p = 0.32$$

$$\chi^2 = 14.58, p = 0.26$$

$$\chi^2 = 6.66, p = 0.88$$

$$\chi^2 = 1.08, p = 0.58$$

$$\chi^2 = 3.16, p = 0.53$$

$$\chi^2 = 3.47, p = 0.48$$

$$\chi^2 = 1.24, p = 0.53$$

$$\chi^2 = 6.2, p = 0.40$$

$$\chi^2 = 5.93, p = 0.43$$

$$p = 0.55 *$$

$$p = 0.53 *$$

$$p = 0.85 *$$

$$p = 0.07 *$$

$$p = 0.88 *$$

$$p = 0.78 *$$

$$p = 0.93 *$$

$$p = 0.02 *$$

$$p = 0.54 *$$

$$p = 0.02 *$$

$$p = 0.25 *$$

$$p = 0.80 *$$

Table 2. Cont.

Molecular Biomarker	Ki-67		p53		Cyclin D1		ABCG2		nEGFR		mEGFR							
absent	26	20		15	31	9	37	9	37	18	28	18	19					
present	4	2	$p = 0.64^*$	3	3	$p = 0.67$	0	6	$p = 0.49^*$	0	6	$p = 0.23$	4	2	$p = 0.5^*$	2	4	$p = 0.25^*$
disease progression																		
no	24	16		12	28	$\chi^2 = 1.59,$	8	32	$p = 0.62^*$	9	31	$\chi^2 = 1.59,$	16	21	$p = 0.51^*$	14	26	$p = 0.66^*$
yes	6	6	$p = 0.54^*$	6	6	$p = 0.66$	1	11		0	12	$p = 0.07$	6	6		5	7	
HPV status																		
negative	28	22		16	34		8	42	$p = 0.38^*$	9	41		21	26	$p = 0.88^*$	17	33	
positive	2	0	$p = 0.22^*$	2	0	$p = 0.11^*$	1	1		0	2	$p = 0.51^*$	1	1		2	0	$p = 0.19^*$
second primary tumor																		
no	27	16		17	26		7	36	$p = 0.75^*$	8	35		18	23	$p = 0.35^*$	16	27	
yes	3	6	$p = 0.11^*$	1	8	$p = 0.24^*$	2	7		9	0	$p = 0.58^*$	4	3		3	6	$p = 0.87^*$

* Fisher's exact test.

When comparing the relationship between the expression of Ki-67 proliferation index and clinicopathological features of patients with OSCC, no statistical significance was found.

When comparing the relationship between the expression of p53 protein and the clinicopathologic features of patients with OSCC, PNI and death from underlying diseases or other diseases were statistically significant. Tumors without PNI had a significantly higher frequency of p53 protein expression than tumors with PNI ($p = 0.02$).

When comparing the association of cyclin D1 expression with clinicopathologic features of patients with OSCC, no statistical significance was found.

When comparing the association of ABCG2 expression with clinicopathologic features of patients with OSCC, statistical significance was found for PNI, whereas no statistically significant differences were found for other parameters.

2.2. Survival Analysis

Only patients with OSCC were included in the survival analysis, and follow-up data were available for all patients. Patients' lifespan was followed from the time of diagnosis and/or surgery until last follow-up or death. All patients were treated surgically. The median follow-up time was 32.26 months with a range of 1 to 98 months. During the follow-up period, 18/52 patients died, of which 10 patients died from the underlying disease and 8 patients died from another cause of death and were censored in the analysis of experience. In addition, disease progression to a higher stage was observed in 12/52 patients during follow up. The median time to disease progression was 15 months with a range of 8 to 84 months.

For all biomarkers analyzed, the previously described cut-off values were used to divide patient groups into those with high or low expression of the tested proteins. In the analysis of survival, the influence of the parameters on overall survival was first determined by the Kaplan–Meier method, and the difference between survival curves was determined by the log-rank test.

When analyzing the influence of tumor clinicopathologic characteristics on overall patient survival, only a difference in survival between patient groups was found with respect to regional metastases ($p = 0.03$), lymphovascular invasion ($p = 0.04$), and the presence of a second primary tumor ($p = 0.01$) (Figure 13). Other previously described clinical and pathological features of the tumor had no effect on overall patient survival. It is important to note that the margin of the preparation, which has been shown to have an impact on overall experience, was negative in all samples and therefore was not statistically significant in this study for monitoring patient experience.

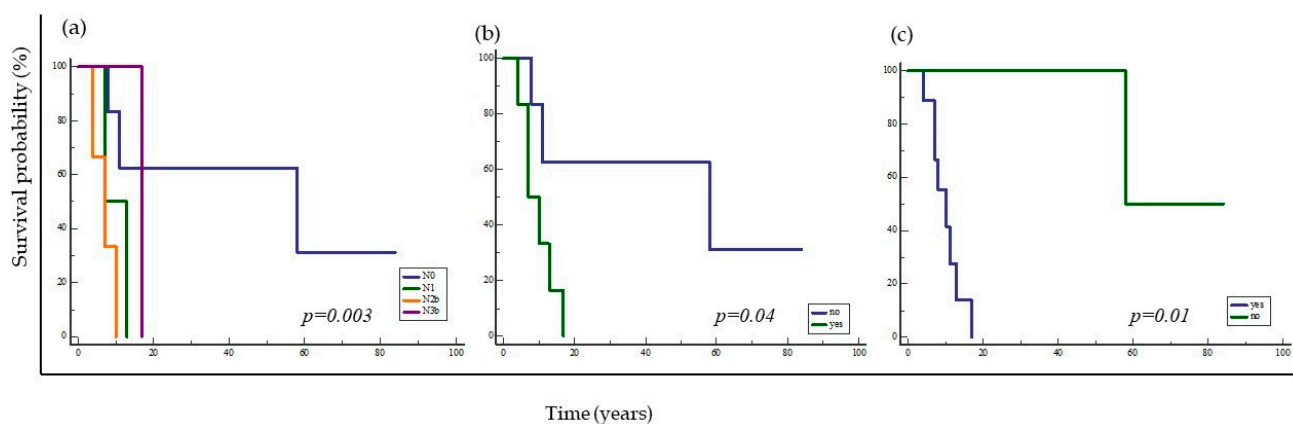

Figure 13. Kaplan–Meier survival curve considering the influence of clinicopathologic tumor characteristics in patients with OSCC. The curve shows significantly shorter survival of patients with higher N stage disease ($p = 0.003$) (a), lymphovascular invasion ($p = 0.04$) (b), and presence of a second primary tumor ($p = 0.01$) (c).

In addition, analysis of patients' overall survival based on the analyzed proteins showed a statistically significant association between nEGFR and survival ($p = 0.004$). Patients with moderate and strong expression of nEGFR (++/+++) in tumor tissue had significantly shorter overall survival compared to patients with negative and weak nEGFR (0/+) (Figure 14). This analysis revealed no difference in survival between patient groups with respect to expression of mEGFR, Ki-67, p53, cyclin D1, and ABCG2.

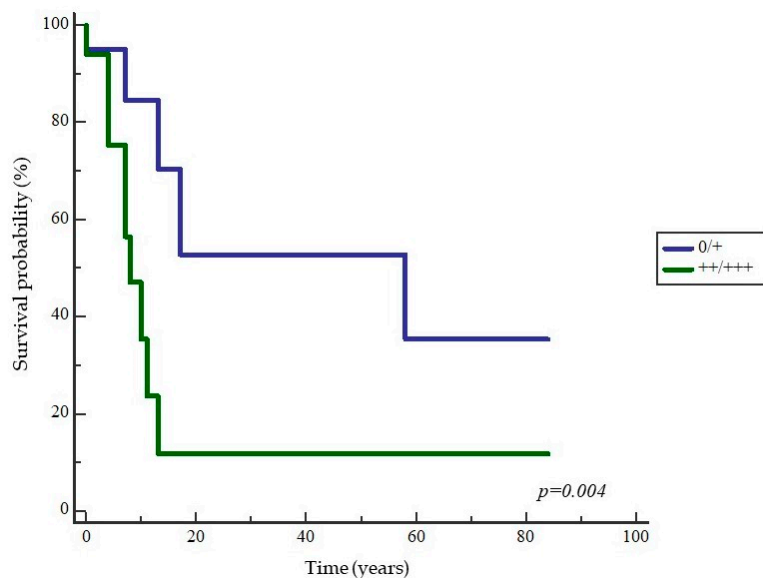

Figure 14. Kaplan–Meier survival curve in relation to nEGFR expression in patients with OSCC. The curve shows significantly shorter survival of patients with moderate and strong expression of nEGFR in tumor tissue ($p = 0.004$).

3. Discussion

Oral squamous cell carcinoma (OSCC) is the most common malignant tumor of the head and neck (HNSCC), i.e., the sixteenth most common cancer worldwide, with a relatively poor five-year survival rate of approximately 55%, despite significant advances in diagnostic and therapeutic procedures over the past 30 years [2,17]. Surgical resection of the tumor with or without neck dissection remains the method of choice in the treatment of OSCC. Adjuvant radiotherapy or chemoradiotherapy is performed depending on the pathohistological features of the tumor [1]. Although the presence of dysplasia in oral leukoplakia and oral erythroplakia is the most important prognostic factor for malignant transformation, the available diagnostic classifications of dysplasia have numerous shortcomings. One of the main reasons is the subjectivity of the observer and the resulting poor reproducibility of the diagnostic criteria, which has been confirmed by numerous studies showing a weak correlation between the degree of dysplasia and the malignant transformation of potentially malignant oral disorders (OPMD) [18–21]. Consequently, new biomarkers need to be found that can be used in routine practice to assess the risk of malignant transformation from premalignant changes in OSCC. Late detection of OSCC, the occurrence of locoregional disease recurrence, and metastatic disease are characterized by poor prognosis, and there is a need for the development of biomarkers for early detection of disease, more reliable prediction of disease prognosis, and selection of appropriate therapy [20]. The fact that patients with similar clinicopathologic features often have different disease progression, response to therapy, and treatment outcome points to the need to identify novel prognostic factors that more accurately determine the biologic behavior of tumors. Biomarkers of genomic instability could accurately measure the risk of malignant transformation from premalignant changes in OSCC and the risk of spread and metastasis of the primary tumor to regional lymph nodes and distant organs [19,22]. According to the results of this study, the mean age of patients with OSCC was 55.21 years,

and the cancer occurred twice as often in men (67.3%; 35/52). The mean age of patients with premalignant changes was 64.22 years, and women were slightly more frequently affected (54%; 27/50). The distribution of age and sex in patients with OSCC depends on geographic location, and our data are consistent with those of European countries [23,24]. The most frequent localizations of premalignant changes and OSCC in the oral cavity were the tongue and the floor of the oral cavity (75%, 39/52 and 64%, and 32/50, respectively), which is consistent with the literature. The aforementioned areas have been shown to be predilection sites for premalignant changes and OSCC due to the deleterious effects of carcinogens that accumulate in the so-called salivary pool. For head and neck tumors, numerous diagnostic and prognostic markers have been investigated in clinical studies, but their clinical significance remains questionable [5,22]. Recent discoveries related to a completely new way of regulating cell proliferation and apoptosis through the independent action of EGFR in the nucleus of numerous tumors, such as ovarian, breast, oropharyngeal, laryngeal, and esophageal carcinoma, have been the basis for studying premalignant and malignant changes in the oral cavity, where the role of this receptor had not been previously elucidated [8,11–16]. In addition to nEGFR, we also analyzed the expression of markers of cell cycle and proliferation (Ki-67, cyclin D1, p53, mEGFR) and markers of tumor stem cells (ABCG2) involved in oral carcinogenesis. Ki-67 is considered one of the most important immunohistochemical markers of cell proliferation and aggressiveness of numerous tumors, such as breast, lung, prostate, cervical, soft tissue, and central nervous system tumors, and its excessive expression is a poor prognostic sign [25–27]. Although the results of studies on Ki-67 and HNSCC are conflicting, there are a larger number of studies indicating that overexpression of Ki-67 is associated with progression of OPMD and with a higher rate of locoregional recurrence as well as distant metastasis and worse OS, DFS, RFS, and MFS in patients with OSCC [28–31]. Moreover, expression in OSCC was inversely proportional to tumor differentiation. A statistically significant difference in the expression of Ki-67 was demonstrated between the groups of patients with OSCC on the one hand and subjects with premalignant changes and the control group on the other hand. In our study, the percentage proliferation index was significantly higher in the group of cancer patients compared with the healthy subjects and those with premalignant changes, whereas no statistically significant difference was demonstrated between the control group and the subjects with leukoplakia and erythroplakia. In the subjects with premalignant changes, the expression of Ki-67 increased statistically significantly with the progression of dysplasia ($p = 0.005$), which is consistent with data from the literature. Sharma, like us, demonstrated a positive correlation between Ki-67 expression and disease progression from low-grade dysplasia to high-grade dysplasia to OSCC in 65 subjects, 40 of whom had OSCC and 25 of whom had premalignant changes [32]. The increase in Ki-67 expression with progression of dysplasia in leukoplakias is the result of an observational study conducted by researchers from India in 2020 on 786 subjects with leukoplakia, of whom 126 had epithelial dysplasia, and 14 patients developed OSCC [33]. Similar results were also obtained by Dwivedi et al. [34]. Comparison of Ki-67 expression with clinicopathologic features of patients with OSCC did not reveal statistical significance. Birajdar's studies found increased expression of Ki-67 in poorly differentiated carcinomas compared with well-differentiated OSCC [35]. In our subject sample, we did not demonstrate a statistically significant association between Ki-67 expression and histologic differentiation of OSCC. The p53 protein is classified as a tumor suppressor protein, and due to its multiple roles in cellular homeostasis, it is classified as a central regulator of the genome. More than 50% of malignancies exhibit excessive p53 expression caused by p53 gene mutations and epigenetic alterations [36,37]. Numerous genetic analyzes have shown a high frequency of p53 gene mutations in the early stages of carcinogenesis in HNSCC (more than 70% of tumors) [38]. In our study, we found significantly higher expression in the group of subjects with OSCC and subjects with premalignant changes compared with the control group, and a statistically significant difference was also found between all analyzed groups. Considering the significant increase in p53 expression in premalignant changes compared with

healthy mucosa and the evidence that expression correlates with malignant transformation of OPMD, as well as the small number of influences of p53 protein on patient experience, it is reasonable to assume that inactivation of this protein is crucial in the early phase of oral carcinogenesis. In our studies, the trend of increased expression of p53 is observed in advanced cancers compared with the early stages of the disease. A statistically significant association between p53 protein expression and clinicopathologic features of patients with OSCC was demonstrated for PNI and death from underlying disease or other diseases. OSCC without PNI had a significantly higher frequency of p53 expression than tumors without PNI ($p = 0.02$). The origin of PNI in head and neck tumors is still largely unknown due to the distinct molecular complexity of the process. It is known that the presence of PNI in HNSCC is a negative prognostic sign, and it is recommended that patients with OSCC and PNI receive postoperative adjuvant radiotherapy. The lack of studies investigating the impact of mutation and overexpression of p53 protein on the occurrence of PNI in patients with OSCC speaks to the complexity of the mechanism of nerve invasion itself. One of the signaling receptors on tumor cells associated with cell migration and PNI is Galanin receptors 2 (GALR2), which is thought to play a very important role in regulating PNI in HNSCC. Banerjee et al. induced cell lines from HNSCC to overexpress GALR2 and observed that this stimulated cell proliferation and tumor cell survival via activation of ERK and Akt in vitro and cell proliferation in vivo [39]. Thus, he proved that GALR2 receptor overexpression plays a protumoral role in HNSCC cells, whereas Kanazawa observed the opposite effect of GALR2 in patients with HNSCC and overexpression of p53 mutations [40]. According to our results, PNI occurred more frequently in advanced disease when the expression of p53 protein was also reduced, suggesting that the effect of p53 expression on the development of PNI is inversely proportional, and that p53 plays a much more important role in early carcinogenesis. Furthermore, the impact of p53 protein overexpression on overall survival of patients with OSCC is unknown. Khan failed to demonstrate a statistically significant correlation with clinicopathologic parameters in a sample of 29 OSCC [41]. In a prospective study by Ogmundsdóttir and colleagues on a sample of 144 subjects with premalignant (OL and lichen ruber planus) and malignant changes of the oral mucosa, they concluded that p53 gene mutations can persist in benign lesions of the oral mucosa for many years without developing malignant disease. Moreover, no association was found between p53 protein expression and OSCC recurrence or disease-related survival, whereas overall survival was shortened in patients overexpressing this protein [42]. Cyclin D1 regulates the cell cycle and plays an important role in tumorigenesis of numerous tumors, including OSCC. Cyclin D1 overexpression has been found in 32 to 88% of malignant tumors [43–45]. According to the results of numerous studies, cyclin D1 is considered a negative independent prognostic factor and biomarker for the aggressiveness of OSCC [46]. Huang demonstrated in 264 subjects with OSCC that overexpression of cyclin D1 was associated with higher tumor stage and poorly differentiated carcinomas, higher rate of regional metastases, and worse DFS and OS (282). In our study, we followed the dynamics of increased expression of cyclin D1 from normal mucosa to premalignant changes to OSCC demonstrating strong expression in 82.6% of tumors (43/52). Moharii et al. observed something similar in 75 patients with premalignant and malignant changes in the oral cavity [47]. We found no statistically significant difference in the dysplasia group in subjects with premalignant changes. When comparing the relationship between cyclin D1 expression and clinicopathologic features in patients with OSCC, no statistically significant differences were found, and there was no effect on the overall outcome. Numerous studies on OSCC have demonstrated the association between cyclin D1 expression and clinicopathologic and prognostic factors in patients with OSCC. Carlos de Vi-cente, Das, Gupta, and Guimaraes found higher expression of cyclin D1 in higher T-stage tumors, which was also confirmed by Zhao 2014 in his meta-analysis [48–51]. Wang and Liu found a statistically significant correlation between cyclin D1 expression and tumor thickness and depth of invasion (DOI) [52]. Many authors have demonstrated the increased expression of cyclin D1 in premalignant transformation and the positive dynamics of in-

creased expression with the progression of dysplasia and progression to OSCC and disease progression. Numerous studies have also demonstrated the association between cyclin D1 expression and disease stage N, which was also confirmed by two meta-analyses in 2014 and 2015 [53,54]. Interestingly, numerous authors such as Bov, Miyamoto, Lam, and Huang have found an increase in cyclin D1 expression with a decrease in tumor differentiation, i.e., an increase in the histological grade of the tumor [55,56]. The results of the present study suggest the opposite: the higher the histologic grade, the lower the expression of cyclin D1. Saawarn showed an increase in cyclin D1 expression with OSCC differentiation in 40 subjects, which is consistent with our observations [56]. Similar results were obtained by Angadi, Krishnapillai, and Das [57,58]. The relationship between cyclin D1 and the degree of tumor differentiation is controversial and has not yet been clarified. This discrepancy in results is partly explained by the use of different histologic criteria for determining cyclin D1 expression. Another explanation was provided by Woods and colleagues in a study of oral keratinocyte cell lines in which stimulation of cyclin D1 expression increased cell proliferation but did not block cell differentiation [59]. This suggests that cyclin D1 is able to directly affect transcriptional regulation of genes involved in oral keratinocyte differentiation independently of CDK. Therefore, Ohnishi concluded in 2014 that cyclin D1 is involved not only in cell proliferation but also in cell differentiation and prevention of cell death in OSCC [60]. Further studies are needed to investigate in detail the role of cyclin D1 in oral keratinocyte differentiation and whether it can modulate cell differentiation in OSCC toward less aggressive histological stages with better prognosis. Expression of the ABCG2 protein, also known as Breast Cancer Resistance Protein (BCRP), was recently discovered as a potential biomarker for the severity of OPMD and OSCC [61–63]. It is responsible for resistance to numerous drugs in many tumors and is one of the markers of tumor stem cells [64,65]. ABCG2 is overexpressed in the side population of tumor stem cells, which play an important role in oral carcinogenesis [66]. When we analyzed the expression of ABCG2, we found a statistically significant difference between the studied groups. The weakest expression of ABCG2 was detected in control mucosa, with an increase in immunoreactivity in the group of patients with premalignant changes and the highest expression of the protein in subjects with OSCC. We also demonstrated a significant increase in ABCG2 expression with progression of dysplasia in premalignant changes. A study by Shi et al. demonstrated the association between ABCG2 expression in oral lichen ruber planus and an increased risk of malignant transformation in a sample of 110 patients, whereas Feng confirmed the potential of ABCG2 in predicting malignant transformation by analyzing ABCG2 expression in healthy oral mucosa, premalignant changes, and oral cavity cancer in 8 cell lines and 189 subjects [62,63]. A detailed analysis of the sublocalization of ABCG2 immunoreactivity has not been described, although several papers mention the possible importance of intracellular localization of the protein. Several studies have observed membranous and nuclear expression of ABCG2 in malignant tumor cells, such as lung and laryngeal carcinomas and glioblastoma multiforme [67–69]. A possible novel role of ABCG2 within the nucleus as a transcriptional regulator involved in modulation of metastasis has been proposed in lung cancer [68]. In our samples, we observed immunoreactivity in the nucleus in addition to membrane and cytoplasmic expression of ABCG2. The main reason for the positive ABCG2 immunoreactivity in the different sublocalizations remains to be clarified in future studies. Analysis of the association between ABCG2 expression and clinicopathological features of OSCC revealed a statistically significant association with PNI ($p = 0.02$), while no statistically significant differences were found for the other parameters analyzed. The role of ABCG2 in OSCC is not known, and there are few studies in the available literature that have analyzed this role, mainly due to the resistance of OSCC to chemotherapy, following the findings related to breast cancer. Yanamoto et al. demonstrated that overexpression of ABCG2 in OSCC was associated with PNI, a higher rate of regional metastasis, and local recurrence in 89 subjects [70].

The concept of concomitant chemoradiotherapy, which includes the use of postoperative radiotherapy and cisplatin-based chemotherapy, has remained unchanged since its

introduction in the 1960s [71]. Although a positive effect on locoregional disease control and survival has been demonstrated in patients with HNSCC, 5-year overall survival has not been significantly prolonged in advanced tumors and ranges from 30% to 60% [72]. The discovery of EGFR overexpression in numerous malignancies and its oncogenic effect on gene expression, cell proliferation, angiogenesis, apoptosis, cell motility and adhesion, and metastasis has led to the development of numerous drugs that inhibit its action. Given the overexpression of EGFR in more than 90% of head and neck tumors and the poorer survival of these patients, it was hypothesized that patients would benefit greatly from the use of anti-EGFR drugs [72]. Numerous inhibitors have been developed. The best known is cetuximab, a chimeric IgG1 monoclonal antibody that binds to the extracellular domain of the EGFR membrane and is approved in combination with radiotherapy for the treatment of advanced HNSCC and as monotherapy for locoregional recurrence and metastatic disease. In 2011, the FDA approved the use of cetuximab in combination with cisplatin-based chemotherapy and 5-FU to treat locoregional recurrence and metastatic disease. However, the fact that less than 20% of HNSCC respond to cetuximab and that concomitant use with chemoradiotherapy does not significantly improve disease outcomes in advanced disease is quite discouraging. Intensive work is being performed to identify possible causes of resistance to cetuximab in tumors with high EGFR expression [73,74]. One of the possible explanations for resistance is translocation of the receptor into the nucleus, which can be induced by irradiation, cetuximab, the effects of cisplatin, increased expression of EGFR ligands, and activation of the src kinase family [75]. This suggests that EGFR in the nucleus may influence the expression and transcription of numerous genes involved in tumorigenesis via other, as yet unknown, multiple downstream signaling pathways. Moreover, in addition to cetuximab, drugs have been developed that inhibit tyrosine kinase activity by binding to the intracellular domain of EGFR. Tyrosine kinase inhibitors (TKIs) such as gefitinib have shown limited clinical efficacy, responding in only 10% to 15% of patients with HNSCC. Less than 5% of HNSCC have EGFR mutations, which may partially explain the reported tumor resistance to TKIs [75]. Recent studies began to focus attention on the cellular sublocalization of EGFR, and it was found that this receptor can be overexpressed in the cytoplasm (cEGFR) as well as in the nucleus (nEGFR) in addition to the membrane, with potentially novel implications for the expression of numerous genes. These results indicate that there are still many unknowns in the action of EGFR that need to be investigated. There are few papers in the literature that have investigated the effects of cEGFR and nEGFR expression in HNSCC, and no single study focused on OSCC [16]. According to the available literature, this study is the first to investigate the expression and impact of nEGFR in premalignant and malignant changes of the oral cavity on malignant transformation and disease progression. A large number of studies have investigated the significance of EGFR overexpression by immunohistochemical methods in HNSCC, which represent a very large heterogeneous group of tumors with different biological behaviors [11–16,76]. Results are often contradictory, in part because of inconsistent quantification of immunohistochemical receptor expression, neglect of receptor expression in single cell compartments, and inclusion of different head and neck tumors in the studies.

Our results show a statistically significant difference in the expression of mEGFR and nEGFR between the studied groups ($p < 0.0001$) with an increase in moderate and strong expression and with the progression of genetic instabilities from the healthy control group, and premalignant changes to the OSCC. The results of this study regarding membrane expression of EGFR in premalignant and malignant changes are consistent with the available results from the literature. Mirza et al. found overexpression of mEGFR in 129 subjects in 51% of patients with premalignant changes and in 67% of patients with OSCC. Furthermore, they demonstrated that overexpression of mEGFR in patients with OSCC negatively affected 5-year OS and was associated with a higher risk of disease recurrence [77]. In 2018, Singala examined the expression of several molecular markers (EGFR, p53, c-erbB2) in 40 oral leukoplakias and 40 OSCC and also found a significant increase in EGFR expression with progression of premalignant changes in OSCC. They

concluded that excessive co-expression of p53 and EGFR may indicate a higher risk of malignant transformation from leukoplakia to OSCC [78]. Ries reached similar conclusions when studying the malignant transformation of 98 leukoplakias, particularly emphasizing that expression of EGFR correlated more strongly with malignant transformation in relation to the degree of dysplasia [79]. Thus, the results of most studies on premalignant and malignant transformation of the oral cavity are consistent with the results of this study when we talk about the expression of mEGFR. In the available literature, there is no single study that investigated the expression of nuclear EGFR in premalignant and malignant transformation of the oral cavity, and therefore we cannot compare our results with the literature. A significant increase in the expression of both membrane and nuclear EGFR already in premalignant changes compared with the control group suggests that these two proteins play an important role in early oral carcinogenesis. When analyzing the correlation of nEGFR expression with mEGFR and markers of the cell cycle, cell proliferation and tumor stem cells in the studied groups, interesting results were found. In the group of patients with premalignant changes, a statistically significant positive correlation was observed between nEGFR and Ki-67, p53, cyclin D1, mEGFR, and ABCG2. Analysis of the correlation between the degree of dysplasia and the markers studied showed a statistically positive correlation with an increase in the degree of dysplasia and an increase in the expression of nEGFR, Ki-67, p53, cyclin D1, and mEGFR, whereas ABCG2, although not statistically significant, showed a visible positive trend. Similar observations of correlation between the studied cell cycle markers and tumor stem cells were demonstrated in patients with OSCC. A statistically significant positive correlation was observed between nEGFR and Ki67, p53, and mEGFR, whereas the correlation with cyclin D1 and ABCG2 was not observed but a positive trend was evident. A statistically significant correlation was observed between mEGFR and Ki67, p53, and nEGFR, whereas the correlation with cyclin D1 showed only a positive statistical trend. Cancer progression occurred in 12 patients with OSCC (23.1%), and 10 patients (19.2%) died as a result of OSCC. The correlation of the analyzed markers was not related to disease progression or death from OSCC. The above results of correlation of nEGFR with other markers studied cannot be compared with data from the literature because of the lack of studies that have investigated nEGFR in premalignant and malignant changes of the oral cavity. We can discuss the above results in the context of studies on other malignancies of the head and neck. Positive correlations between nEGFR and other investigated biomarkers in premalignant changes and dysplasias can be explained by the influence of EGFR on stimulating cell proliferation and blocking apoptosis, which has been confirmed in previous studies [7–11]. It is known that EGFR in the nucleus can activate transcription of cyclin D1 by binding to the promoter site of the CCND1 gene, which may explain the positive correlation between the aforementioned biomarkers. Blocking apoptosis is also possible by reducing CKI activity caused by mutations and overexpression of EGFR [7]. Ki-67 expression is closely related to cell proliferation and tumor cell growth, which is consistent with our results and the fact that an increase in Ki-67 expression is expected with the progression of dysplasia and OSCC. This was demonstrated by Jing et al. when they analyzed 396 samples of OSCC, oral dysplasia, and healthy oral mucosa [28]. Numerous studies have confirmed the high expression of the p53 gene in OSCC (54%, 75%, 95%, and 65%), and a trend toward increased expression with progression of premalignant changes in the oral cavity from hyperplasia to dysplasia to cancer has been noted [80–82]. Disruptive and nondisruptive mutations of the p53 protein result in impaired function of this protein with the inability to induce apoptosis in damaged cells. Liu demonstrated in hepatocellular carcinoma cell lines that nEGFR can affect cell apoptosis by stimulating the expression of SOS1, which then activates the HRAS/PI3K/AKT pathway, leading to nuclear translocation of p-AKT and Bcl-2. The interaction between p-AKT and ASPP2 facilitates the binding of Bcl-2 to p53, leading to the release of p53 from the pro-apoptotic gene promoter. Activation of the HRAS/PI3K/AKT pathway by nEGFR-induced SOS1 also inhibits cisplatin-induced apoptosis [83]. In 2021, Marijić et al. examined the expression of mEGFR and nEGFR in laryngeal polyps, dysplasias, and squamous cell carcinomas, and confirmed

a significantly higher frequency of strong nEGFR expression in cancer, dysplasias, and polyps, as well as strong expression of mEGFR in cancer and laryngeal dysplasias compared with polyps [16]. This was confirmed by our studies on premalignant changes and OSCC. In the group of subjects with OSSC, we observed a positive correlation of membrane and nuclear EGFR expression in agreement with the results of Psyrrri et al. in oropharyngeal carcinomas [14]. Marijić demonstrated the inverse expression of mEGFR and nEGFR in squamous cell carcinomas of the larynx and concluded that only one EGFR signaling pathway, membrane or nuclear, controls further carcinogenesis in tumors [16]. The results of this study suggest that both EGFR signaling pathways influence carcinogenesis, possibly stimulating each other and possibly acting independently. One of the aims of this study was to analyze the expression level of nEGFR in relation to the studied clinical and pathological features of patients with OSCC. We did not find a single statistically significant association, which is similar to the results of Marijić and Psyria, on laryngeal and oral cavity cancer, whereas there are no comparable studies on the association between nEGFR and OSCC in the available literature [14,16]. When analyzing mEGFR in relation to the investigated clinicopathologic features of OSCC, we also did not find a single statistically significant correlation. Shahsavari failed to demonstrate any correlation between mEGFR expression and clinicopathologic features of OSCC, consistent with our findings [84]. In contrast, Costa et al. demonstrated the negative impact of EGFR on disease progression in individuals younger than 40 years, which contradicts our observations [85]. Abbas demonstrated an increase in mEGFR expression with an increasing histologic grade of the tumor in 30 OSCC and concluded that EGFR can be used as an indicator of tumor aggressiveness [86]. All of the aforementioned studies were performed on a small number of subjects, and there is a need for large multicenter studies that demonstrate the true relationship between membrane and nuclear EGFR expression and tumor clinicopathologic features.

In patients with OSSC, we additionally analyzed the impact of the investigated biomarkers and tumor clinicopathologic features on the overall patient experience. The median follow-up time of patients was 32.26 months. During this time, 18 patients died, ten of them from oral cavity cancer and the other eight from another cause unrelated to OSCC. Nine patients developed a second primary tumor during the follow-up period. Patients with OSCC who had regional disease, lymphatic invasion and the presence of a second primary tumor had significantly worse overall survival compared with patients without these features. According to the results of Brand's study of 594 patients with OSCC, the 1-year, 5-year, and 10-year cumulative risks of other primary tumors and disease recurrence were 17%, 30%, and 37%, respectively, and almost all locoregional disease recurrences occurred within the first 2 years after treatment. Other primary tumors significantly worsen the overall patient experience, making lifelong surveillance of patients with head and neck tumors extremely important because of the possible occurrence of other tumors in the oral cavity, which is genetically damaged by the accumulation of known risk factors. The lung and liver are the most common sites for other primary tumors outside the head and neck region, and it is occasionally necessary to screen with radiologic methods [87]. The presence of metastases in the regional lymph nodes decreases the survival rate of oral cavity cancer by 50% for each individual stage of disease. According to the TNM classification, the N stage of the disease is divided into four categories (N0-N3). The higher the N stage of the disease, the shorter the overall survival. In the presence of regional metastases, the patient is at least in the III stage of disease with a significantly reduced 5-year survival rate of about 51% compared with localized disease (stage I/ II), in which the survival rate is about 82% (1–2, 18). A Kaplan–Meier analysis of survival of patients with OSCC, depending on the expression of the markers studied, revealed a statistically significant shorter overall survival in patients with moderate and strong expression of nEGFR in tumor tissue compared to patients with weak expression. According to the available literature, these are the first results of a study investigating the impact of nEGFR expression in OSCC on overall patient survival (OS). Marijić demonstrated the negative impact of excessive expression of nEGFR on overall survival in laryngeal carcinomas, whereas Psyrrri proved the same

in oropharyngeal tumors [14,16]. Schmidt-Ullrich et al. demonstrated that irradiation of tumors leads to activation and internalization of EGFR in the nucleus [88]. Dittman demonstrated that EGFR and DNA-PK form a complex in the nucleus after irradiation, leading to increased DNA repair activity and acquired resistance to radiotherapy [89]. Treatment of carcinomas with cisplatin has also been shown to induce nuclear translocation of EGFR and increase resistance to chemotherapy [75]. This suggests that nEGFR plays an important role in DNA damage repair, which may explain the results of this study. In addition, we performed prognostic analyzes of clinicopathologic parameters for disease progression and death in OSCC. Alcohol consumption, clinical tumor stage, and PNI were found to be strong predictors of disease progression, whereas the presence of regional metastases, PNI, the number of positive lymph nodes, LVI, clinical tumor stage, and alcohol consumption were found to be strong predictors of death in patients with OSCC. The above observations are consistent with data from the literature [1,4,90].

Finally, the role of nEGFR in malignant tumors of the head and neck has not been adequately studied, whereas its role in premalignant and malignant changes in the oral cavity is unknown according to the available literature. The rapid increase in research related to the nuclear expression of EGFR was triggered by discoveries about the effects of this receptor on resistance to chemotherapy and radiotherapy. This demonstrates the complexity and inadequate knowledge of the signaling pathways mediated by EGFR. According to the available literature, this is the first study to investigate the impact of nEGFR expression in premalignant and malignant changes of the oral cavity and the negative impact on the overall experience of patients with OSCC. The above results suggest that nEGFR plays an important role in the development of OSCC. With readily available and convenient immunohistochemical methods, we can determine the expression of this receptor in the nucleus and widely apply it in clinical practice to more accurately determine the malignancy risk of precancerous lesions of the oral cavity compared with previous semiquantitative methods for determining dysplasia. Molecular quantification of the progression of premalignant changes in the oral mucosa would influence the type and extent of treatment and the frequency of patient follow-up. In OSCC resection, the application of molecular diagnostics could greatly alter the principles of tumor treatment by determining not only surgically or pathohistologically healthy margins but also the need for elective neck dissection or adjuvant treatment. Further studies in a large sample of subjects are needed to additionally and comprehensively investigate the role of nEGFR in OSCC and its interaction with membrane and cytoplasmic epidermal growth factor receptors. The only drawback we would cite to the use of nEGFR is the somewhat weaker visualization of the immunohistochemical response, as it is still an experimental antibody where the experience of the pathologist in reading is very important.

4. Materials and Methods

4.1. Patients

The study involved 161 patients treated at the Department of Maxillofacial Surgery, Dubrava University Hospital. They were divided into three groups: 50 patients with premalignant changes (leukoplakia and erythroplakia), 52 patients with invasive oral squamous cell carcinoma, and 59 subjects in the control group who had their mucosa removed due to non-tumour disease. All patients were followed for a period of at least 5 years. Inclusion criteria for patients were: clinically and pathohistologically verified premalignant change or OSCC; primary surgically-treated patients with OSCC; available pathohistological material for immunohistochemical analysis; available clinically and pathohistologically relevant data from medical history, hospital information system, clinical oncology database, and cancer registry of the Croatian Institute of Public Health. Patients previously treated for head and neck malignancy, patients with insufficient samples for immunohistochemical analysis, and patients with inadequate follow up or incomplete medical documentation were not included in this study.

4.2. Pathohistological Samples

Paraffin-embedded archival specimens from biopsies of premalignant changes (leukoplakia and erythroplakia), resected primary OSCC, and excised oral mucosal tissues with nonmalignant disease were used for this study. To confirm the diagnosis and to determine the adequacy of the quality and quantity of the pathohistological material, two pathologists from the Department of Pathology and Cytology of Dubrava University Hospital examined the subjects' specimens again separately. The specimens were first fixed in 10% buffered formalin (Kemika, Zagreb, Croatia), embedded in paraffin, cut into 3 to 4 μm thick sections, deparaffinized, and stained with hemalaun-eosin (HE).

4.3. Immunohistochemical Staining

In this study, 2–3 μm thick sections were prepared from the paraffin blocks and then dewaxed in a thermostat. To determine the expression of p53 and mEGFR proteins in the samples after deparaffinization, predigestion was performed in a thermbath (PT-link, DAKO, Glostrup, Denmark), followed by the use of "EnVision target Retrieval solution, High pH" (DAKO, Denmark), i.e., predigestion with exposure of epitopes by heat in a microwave oven with pH6 buffer to determine the expression of nEGFR and ABCG2 proteins. Immunohistochemical staining was performed using an automated immunohistochemical system (DAKO autostainer, DAKO, Denmark). For immunohistochemical staining, a "ready-to-use" p53 antibody (mouse monoclonal antibody, clone DO-7, DAKO, Denmark) was used with a 45-min incubation; an NCL-L EGFR antibody (Leica; Novocastra, Newcastle upon Tyne, UK) at dilution 1:50 with a 60-min incubation; an EGFR antibody (Thermo Fisher Scientific, Invitrogen, LSG Bioproduction, Waltham, M, USA), clone EGFR-1, at a dilution of 1:25 with a 90-min incubation; or ABCG2 antibody, clone B-1, at a dilution of 1:25 with a 90-min incubation. Immunohistochemical staining expression was detected by an indirect method using the EnVision detection kit (DAKO, Denmark). Subsequently, preparations were contrasted with hemalaun (1 min) and placed in an ascending series of alcohol (70–100%), and then in xylene and glass coverslip. Colon tissue served as a positive control for p53 and placental tissue for mEGFR, while paraffin-embedded breast tissue was used for nEGFR and ABCG2 according to the recommendations of the manufacturer of the antibodies tested.

For immunohistochemical analysis of cyclin D1 and Ki-67 expression, pre-digestion was performed in the Ventana BenchMark Ultra instrument (Roche Diagnostics, Basel, Switzerland) with thermostats and ULTRA Cell Conditioning Solution after deparaffinization. Immunohistochemical staining was performed using an automated immunohistochemical system. The optiViewUniversal DAB detection kit (Ventana Medical Systems) was used for visualization. Cyclin D1 antibody (rabbit monoclonal antibody, clone EP12, DAKO, Denmark) at a dilution of 1:75 with an incubation time of 12 min at a temperature of 37 °C and Ki67 antibody (mouse monoclonal antibody, clone MIB-1, DAKO, Denmark) at a dilution of 1:75 with an incubation time of 16 min at a temperature of 37 °C were both used for immunohistochemical staining. The resulting complex was visualized with hydrogen peroxide and the chromogen DAB, which forms a brown precipitate visible under the light microscope. This was followed by contrasting with hemalaun (1 min) and running through an ascending series of alcohol (70–100%), xylene, and coverslip. Paraffin-embedded tonsil tissue was used as a positive control for cyclin D1 and Ki-67.

4.4. Evaluation of Immunohistochemical Staining

In assessing cell proliferation index (Ki-67) expression, we relied on numerous papers in the literature that set the "cut-off" value at 30% of positively-stained nuclei. We classified lesions with more than 30% positive nuclei as highly proliferative, whereas lesions with less than 30% positive nuclei were classified as weakly to moderately proliferative [91].

Immunohistochemical expression of p53 and cyclin D1 was based on the Allred scoring system combining staining intensity and percentage of positively-stained nuclei [92]. Depending on the percentage of positively-stained nuclei, we divided expression into five

categories. We labeled the lesions that did not have a single positively-stained nucleus with number 0 (negative lesions), the percentage of positive nuclei up to 1% with number 1, the percentage of positive nuclei from 1–10% with number 2, the percentage of positive nuclei from 10–33% with number 3, the percentage of positive nuclei from 34–66% with number 4, and number 5 if the lesions had more than 67% positively-stained nuclei. We also divided the intensity of staining into three categories, so that we assigned the number 0 as negative intensity of staining for lesions, in which not a single nucleus was stained under high magnification on the light microscope ($\times 400$); the number 1 was assigned for lesions with weak intensity of staining, where the staining is visible only at high magnification ($\times 400$); number 2 was assigned for lesions with moderate staining intensity, where the colored lesions are easily visible even at low magnification ($\times 100$); and number 3 or strong staining was assigned for lesions where the staining is clearly visible at low magnification. We divided the total sum of values for intensity of nuclear staining (0–3) and the percentage of positively-stained nuclei (0–5) of lesions into three groups: (0)—negative lesions or lesions with weak expression (sum 0–2); (+)—lesions with moderate growth (sum 3–5); and (++)—lesions with strong expression (sum 6–8). To evaluate the immunoreactivity of the ABCG2 protein with an experimental antibody, we used a scoring system previously described by Abdulmajeed [93]. This classification system combined the intensity of staining (0 = no staining to 4 = dark brown staining) and the percentage of positively-stained epithelial cells (0% = score 0; <25% = score 1; 25–49% = score 2; 50–74% = score 3; 75–100% = score 4), and lesions were classified into four groups: (0)—negative lesions; (+)—lesions with weak expression (sum 1–2); (++)—lesions with moderate expression (sum 3–5); and (+++)—lesions with strong expression (sum 6–8). We assessed membrane expression of EGFR according to the work of Cho EY et al.: (0)—no membrane staining or positivity in $\leq 10\%$ of cells; (+) incomplete membrane staining in $>10\%$ of cells; (++) weak to moderately complete membrane staining in $>10\%$ of cells; and (+++) strong and complete membrane staining in $>10\%$ of cells [17]. To quantify nEGFR expression, we used the criteria described by Lo et al. We divided nEGFR immunoreactivity into four groups depending on the percentage of positive cells: (0) no nuclear staining; (+) 1–17% cells with positive nuclear staining; (++) 18–35% of cells with positive nuclear staining; and (+++) $> 35\%$ of cells with positive nuclear staining [8].

4.5. Statistical Analysis

Statistical processing of the data was performed with the statistical computer program MedCalc, version 12.5.0 (MedCalc Software, Ostend, Belgium; <https://www.medcalc.org>, accessed on 15 May 2021), and the results were presented in tables and graphs. Values of continuous variables are presented as mean \pm standard deviation. Categorical (qualitative) data are presented in frequencies and percentages. Analysis of the distribution of the measured variables (Kolmogorov–Smirnov test) determines the difference in the distribution of each variable; the normality of the distribution varies from parameter to parameter, so the one-way ANOVA test (for data with normal distribution) and the non-parametric Kruskal–Wallis method were used to compare more than two groups of subjects. A Student–Newman–Keuls post hoc test was used to test for differences between groups. In addition, the nonparametric Mann–Whitney test was used. Associations (correlations) between individual parameters were examined using the Pearson test or the Spearman test and the regression model, depending on the normality of the data distribution. To test for differences in nominal variables, Fisher’s exact test or the χ^2 test was used. In addition, the odds ratio with the confidence interval was calculated for each variable. The relationship between the expression of the analyzed biomarkers and the overall survival of the subjects was assessed by the Kaplan–Meier method, and the difference between the survival curves was determined by the log-rank test. The potential prognostic value of the analyzed biomarkers was determined with the ROC (Receiver Operating Characteristic) analysis. Test results were considered significant when $p \leq 0.05$.

5. Conclusions

The results of this study suggest a possibly important independent role of nEGFR in oral carcinogenesis. Our results point to the importance of identifying molecular markers that help us to identify the size of genetically altered and apparently healthy oral cavity mucosa and to distinguish high-risk patients with premalignant and malignant changes, which could have implications for changing the current treatment approach for these patients.

Author Contributions: Conceptualization, M.T. and I.L.; methodology, M.T., M.R., D.M. and I.L.; software, M.R.; validation, M.R., D.M. and I.L.; formal analysis, M.R.; investigation, M.T., M.R.; resources, I.L. and D.M.; data curation, M.T.; writing—original draft preparation, M.T. and M.R.; writing—review and editing, I.L. and D.M.; visualization, M.T., D.M. and M.R.; supervision, I.L. and D.M.; project administration, M.T. All authors have read and agreed to the published version of the manuscript.

Funding: This research received no external funding.

Institutional Review Board Statement: The study was conducted in accordance with the Declaration of Helsinki and approved by the Institutional Review Board of Dubrava University Hospital, Zagreb (2021/2202-06, 22 February 2021).

Informed Consent Statement: Informed consent was obtained from all subjects involved in the study.

Data Availability Statement: All data generated or analyzed during this study are included in this published article.

Conflicts of Interest: The authors declare no conflict of interest.

References

1. Shah, J.; Patel, S.; Singh, B. *Jatin Shah's Head and Neck Surgery and Oncology*, 4th ed.; Mosby: Maryland Heights, MI, USA, 2019.
2. Sung, H.; Ferlay, J.; Siegel, R.L.; Laversanne, M.; Soerjomataram, I.; Jemal, A.; Bray, F. Global Cancer Statistics 2020: GLOBOCAN Estimates of Incidence and Mortality Worldwide for 36 Cancers in 185 Countries. *CA Cancer J. Clin.* **2021**, *71*, 209–249. [[CrossRef](#)] [[PubMed](#)]
3. Patel, S.C.; Carpenter, W.R.; Tyree, S.; Couch, M.E.; Weissler, M.; Hackman, T.; Hayes, D.N.; Shores, C.; Chera, B.S. Increasing incidence of oral tongue squamous cell carcinoma in young white women, age 18 to 44 years. *J. Clin. Oncol.* **2011**, *29*, 1488–1494. [[CrossRef](#)] [[PubMed](#)]
4. Neville, B.W.; Day, T.A. Oral cancer and precancerous lesions. *CA Cancer J. Clin.* **2002**, *52*, 195–215. [[CrossRef](#)]
5. Budach, V.; Tinhofer, I. Novel prognostic clinical factors and biomarkers for outcome prediction in head and neck cancer: A systematic review. *Lancet Oncol.* **2019**, *20*, e313–e326. [[CrossRef](#)] [[PubMed](#)]
6. Hsieh, J.C.; Wang, H.-M.; Wu, M.-H.; Chang, K.-P.; Chang, P.-H.; Liao, C.-T.; Liao, C.-T. Review of emerging biomarkers in head and neck squamous cell carcinoma in the era of immunotherapy and targeted therapy. *Head Neck* **2019**, *41* (Suppl. 1), 19–45. [[CrossRef](#)]
7. Lin, S.-Y.; Makino, K.; Xia, W.; Matin, A.; Wen, Y.; Kwong, K.Y.; Bourguignon, L.; Hung, M.-C. Nuclear localization of EGF receptor and its potential new role as a transcription factor. *Nature* **2001**, *3*, 802–808. [[CrossRef](#)] [[PubMed](#)]
8. Lo, H.-W.; Xia, W.; Wei, Y.; Ali-Seyed, M.; Huang, S.-F.; Hung, M.-C. Novel prognostic value of nuclear epidermal growth factor receptor in breast cancer. *Cancer Res* **2005**, *65*, 338–348. [[CrossRef](#)]
9. Hanada, N.; Lo, H.-W.; Day, C.-P.; Pan, Y.; Nakajima, Y.; Hung, M.-C. Co-regulation of B-Myb expression by E2F1 and EGF receptor. *Mol. Carcinog.* **2006**, *45*, 10–17. [[CrossRef](#)]
10. Hung, L.-Y.; Tseng, J.T.-C.; Lee, Y.-C.; Xia, W.; Wang, Y.-N.; Wu, M.-L.; Chuang, Y.-H.; Lai, C.-H.; Chang, W.-C. Nuclear epidermal growth factor receptor (EGFR) interacts with signal transducer and activator of transcription 5 (STAT5) in activating Aurora-A gene expression. *Nucleic Acids Res.* **2008**, *36*, 4337–4351. [[CrossRef](#)]
11. Hadžisejdić, I.; Mustać, E.; Jonjić, N.; Petković, M.; Grahovac, B. Nuclear EGFR in ductal invasive breast cancer: Correlation with cyclin-D1 and prognosis. *Mod. Pathol.* **2010**, *23*, 392–403. [[CrossRef](#)]
12. Kamio, T.; Shigematsu, K.; Sou, H.; Kawai, K.; Tsuchiyama, H. Immunohistochemical expression of epidermal growth factor receptors in human adrenocortical carcinoma. *Hum. Pathol.* **1990**, *21*, 277–282. [[CrossRef](#)]
13. Lipponen, P.; Eskelinen, M. Expression of epidermal growth factor receptor in bladder cancer as related to established prognostic factors, oncoprotein (c-erbB-2, p53) expression and long-term prognosis. *Br. J. Cancer* **1994**, *69*, 1120–1125. [[CrossRef](#)]
14. Psyrri, A.; Yu, Z.; Weinberger, P.M.; Sasaki, C.; Haffty, B.; Camp, R.; Rimm, D.; Burtneß, B.A. Quantitative determination of nuclear and cytoplasmic epidermal growth factor receptor expression in oropharyngeal squamous cell cancer by using automated quantitative analysis. *Clin. Cancer Res.* **2005**, *11*, 5856–5862. [[CrossRef](#)]

15. Xia, W.; Wei, Y.; Du, Y.; Liu, J.; Chang, B.; Yu, Y.-L.; Huo, L.-F.; Miller, S.; Hung, M.-C. Nuclear expression of epidermal growth factor receptor is a novel prognostic value in patients with ovarian cancer. *Mol. Carcinog.* **2009**, *48*, 610–617. [[CrossRef](#)] [[PubMed](#)]
16. Marijić, B.; Braut, T.M.; Babarović, E.M.; Krstulja, M.M.; Maržić, D.; Avirović, M.M.; Kujundžić, M.M.; Hadžisejdić, I.M. Nuclear EGFR Expression Is Associated With Poor Survival in Laryngeal Carcinoma. *Appl. Immunohistochem. Mol. Morphol.* **2021**, *29*, 576–584. [[CrossRef](#)]
17. Cho, E.Y.; Choi, Y.-L.; Han, J.J.; Kim, K.-M.; Oh, Y.L. Expression and amplification of Her2, EGFR and cyclin D1 in breast cancer: Immunohistochemistry and chromogenic in situ hybridization. *Pathol. Int.* **2008**, *58*, 17–25. [[CrossRef](#)]
18. Parakh, M.K.; Ulaganambi, S.; Ashifa, N.; Premkumar, R.; Jain, A.L. Oral potentially malignant disorders: Clinical diagnosis and current screening aids: A narrative review. *Eur. J. Cancer Prev.* **2020**, *29*, 65–72. [[CrossRef](#)] [[PubMed](#)]
19. Elbehi, A.M.; Anu, R.; Ekine-Afolabi, B.; Cash, E. Emerging role of immune checkpoint inhibitors and predictive biomarkers in head and neck cancers. *Oral Oncol.* **2020**, *109*, 104977. [[CrossRef](#)] [[PubMed](#)]
20. Farah, C.S. Molecular, genomic and mutational landscape of oral leukoplakia. *Oral Dis.* **2021**, *27*, 803–812. [[CrossRef](#)] [[PubMed](#)]
21. Ranganathan, K.; Kavitha, L. Oral epithelial dysplasia: Classifications and clinical relevance in risk assessment of oral potentially malignant disorders. *J. Oral Maxillofac. Pathol.* **2019**, *23*, 19–27. [[CrossRef](#)] [[PubMed](#)]
22. Economopoulou, P.; De Bree, R.; Kotsantis, I.; Psyrris, A. Diagnostic Tumor Markers in Head and Neck Squamous Cell Carcinoma (HNSCC) in the Clinical Setting. *Front. Oncol.* **2019**, *9*, 827. [[CrossRef](#)] [[PubMed](#)]
23. Li, R.; Koch, W.M.; Fakhry, C.; Gourin, C.G. Distinct Epidemiologic Characteristics of Oral Tongue Cancer Patients. *Otolaryngol. Neck Surg.* **2013**, *148*, 792–796. [[CrossRef](#)] [[PubMed](#)]
24. Sarode, G.; Maniyar, N.; Sarode, S.C.; Jafer, M.; Patil, S.; Awan, K.H. Epidemiologic aspects of oral cancer. *Dis. Mon.* **2020**, *66*, 100988. [[CrossRef](#)] [[PubMed](#)]
25. Sorbye, S.W.; Kilvaer, T.K.; Valkov, A.; Donnem, T.; Smeland, E.; Al-Shibli, K.; Bremnes, R.M.; Busund, L.-T. Prognostic Impact of Jab1, p16, p21, p62, Ki67 and Skp2 in Soft Tissue Sarcomas. *PLoS ONE* **2012**, *7*, e47068. [[CrossRef](#)] [[PubMed](#)]
26. Josefsson, A.; Wikström, P.; Egevad, L.; Granfors, T.; Karlberg, L.; Stattin, P.; Bergh, A. Low endoglin vascular density and Ki67 index in Gleason score 6 tumours may identify prostate cancer patients suitable for surveillance. *Scand. J. Urol. Nephrol.* **2012**, *46*, 247–257. [[CrossRef](#)]
27. Ishihara, M.; Mukai, H.; Nagai, S.; Onozawa, M.; Nihei, K.; Shimada, T.; Wada, N. Retrospective analysis of risk factors for central nervous system metastases in operable breast cancer: Effects of biologic subtype and Ki67 overexpression on survival. *Oncology* **2013**, *84*, 135–140. [[CrossRef](#)]
28. Jing, Y.; Zhou, Q.; Zhu, H.; Zhang, Y.; Song, Y.; Zhang, X.; Huang, X.; Yang, Y.; Ni, Y.; Hu, Q. Ki-67 is an independent prognostic marker for the recurrence and relapse of oral squamous cell carcinoma. *Oncol. Lett.* **2019**, *17*, 974–980. [[CrossRef](#)]
29. Takkem, A.; Barakat, C.; Zakarea, S.; Zaid, K.; Najmeh, J.; Ayoub, M.; Seirawan, M.Y. Ki-67 Prognostic Value in Different Histological Grades of Oral Epithelial Dysplasia and Oral Squamous Cell Carcinoma. *Asian Pac. J. Cancer Prev.* **2018**, *19*, 3279–3286. [[CrossRef](#)]
30. Lopes, V.K.M.; de Jesus, A.S.; de Souza, L.L.; Miyahara, L.A.N.; Guimarães, D.M.; Pontes, H.A.R.; Pontes, F.S.C.; de Carvalho, P.L. Ki-67 protein predicts survival in oral squamous carcinoma cells: An immunohistochemical study. *Braz. Oral Res.* **2017**, *31*, e66. [[CrossRef](#)]
31. Xie, S.; Liu, Y.; Qiao, X.; Hua, R.-X.; Wang, K.; Shan, X.-F.; Cai, Z.-G. What is the Prognostic Significance of Ki-67 Positivity in Oral Squamous Cell Carcinoma? *J. Cancer* **2016**, *7*, 758–767. [[CrossRef](#)]
32. Sharma, S.; Maheshwari, V.; Narula, V.; Verma, S.; Jain, A.; Alam, K. Prognostic and Predictive Impact of Ki-67 in Premalignant and Malignant Squamous Cell Lesions of Oral Cavity. *Int. J. Head Neck Surg.* **2013**, *4*, 61–65. [[CrossRef](#)]
33. Mondal, K.; Mandal, R.; Sarkar, B.C. Importance of Ki-67 Labeling in Oral Leukoplakia with Features of Dysplasia and Carcinomatous Transformation: An Observational Study over 4 Years. *South Asian J. Cancer* **2020**, *9*, 099–104. [[CrossRef](#)]
34. Dwivedi, N.; Chandra, S.; Kashyap, B.; Raj, V.; Agarwal, A. Suprabasal expression of Ki-67 as a marker for the severity of oral epithelial dysplasia and oral squamous cell carcinoma. *Contemp. Clin. Dent.* **2013**, *4*, 7–12. [[CrossRef](#)]
35. Birajdar, S.S.; Radhika, M.; Paremala, K.; Gadivan, M.; Sudhakara, M.; Soumya, M. Expression of Ki-67 in normal oral epithelium, leukoplakic oral epithelium and oral squamous cell carcinoma. *J. Oral Maxillofac. Pathol.* **2014**, *18*, 169–176. [[CrossRef](#)]
36. Ozaki, T.; Nakagawara, A. Role of p53 in Cell Death and Human Cancers. *Cancers* **2011**, *3*, 994–1013. [[CrossRef](#)]
37. Renzi, A.; De Bonis, P.; Morandi, L.; Lenzi, J.; Tinto, D.; Rigillo, A.; Bettini, G.; Bellei, E.; Sabatini, S. Prevalence of p53 dysregulations in feline oral squamous cell carcinoma and non-neoplastic oral mucosa. *PLoS ONE* **2019**, *14*, e0215621. [[CrossRef](#)] [[PubMed](#)]
38. Tandon, S.; Tudur-Smith, C.; Riley, R.D.; Boyd, M.T.; Jones, T.M. A systematic review of p53 as a prognostic factor of survival in squamous cell carcinoma of the four main anatomical subsites of the head and neck. *Cancer Epidemiol. Biomark. Prev.* **2010**, *19*, 574–587. [[CrossRef](#)]
39. Banerjee, R.; Van Tubergen, E.A.; Scanlon, C.S.; Broek, R.V.; Lints, J.P.; Liu, M.; Russo, N.; Inglehart, R.C.; Wang, Y.; Polverini, P.J.; et al. The G protein-coupled receptor GALR2 promotes angiogenesis in head and neck cancer. *Mol. Cancer Ther.* **2014**, *13*, 1323–1333. [[CrossRef](#)] [[PubMed](#)]

40. Kanazawa, T.; Misawa, K.; Misawa, Y.; Maruta, M.; Uehara, T.; Kawada, K.; Nagatomo, T.; Ichimura, K. Galanin receptor 2 utilizes distinct signaling pathways to suppress cell proliferation and induce apoptosis in HNSCC. *Mol. Med. Rep.* **2014**, *10*, 1289–1294. [[CrossRef](#)] [[PubMed](#)]
41. Khan, Z.; Tiwari, R.P.; Mulherkar, R.; Sah, N.K.; Prasad, G.B.K.S.; Shrivastava, B.R.; Bisen, P.S. Detection of survivin and p53 in human oral cancer: Correlation with clinicopathologic findings. *Head Neck* **2009**, *31*, 1039–1048. [[CrossRef](#)]
42. Ögmundsdóttir, H.M.; Björnsson, J.; Holbrook, W.P. Role of TP53 in the progression of pre-malignant and malignant oral mucosal lesions. A follow-up study of 144 patients. *J. Oral Pathol. Med.* **2009**, *38*, 565–571. [[CrossRef](#)] [[PubMed](#)]
43. Baldin, V.; Lukas, J.; Marcote, M.J.; Pagano, M.; Draetta, G. Cyclin D1 is a nuclear protein required for cell cycle progression in G1. *Genes Dev.* **1993**, *7*, 812–821. [[CrossRef](#)]
44. Bartkova, J.; Lukas, J.; Strauss, M.; Bartek, J. Cyclin D1 oncoprotein aberrantly accumulates in malignancies of diverse histogenesis. *Oncogene* **1995**, *10*, 775–778. [[PubMed](#)]
45. Fu, M.; Wang, C.; Li, Z.; Sakamaki, T.; Pestell, R.G. Minireview: Cyclin D1: Normal and Abnormal Functions. *Endocrinology* **2004**, *145*, 5439–5447. [[CrossRef](#)]
46. Binabaj, M.M.; Bahrami, A.; Khazaei, M.; Ryzhikov, M.; Ferns, G.A.; Avan, A.; Hassanian, S.M. The prognostic value of cyclin D1 expression in the survival of cancer patients: A meta-analysis. *Gene* **2020**, *728*, 144283. [[CrossRef](#)]
47. Moharil, R.B.; Khandekar, S.; Dive, A.; Bodhade, A. Cyclin D1 in oral premalignant lesions and oral squamous cell carcinoma: An immunohistochemical study. *J. Oral Maxillofac. Pathol.* **2020**, *24*, 397. [[CrossRef](#)] [[PubMed](#)]
48. de Vicente, J.C.; Herrero-Zapatero, A.; Fresno, M.F.; López-Arranz, J.S. Expression of cyclin D1 and Ki-67 in squamous cell carcinoma of the oral cavity: Clinicopathological and prognostic significance. *Oral Oncol.* **2002**, *38*, 301–308. [[CrossRef](#)] [[PubMed](#)]
49. Gupta, S.; Khan, H.; Husain, N.; Misra, S.; Singh, N.; Negi, M. Prognostics of Cyclin-D1 expression with chemoradiation response in patients of locally advanced oral squamous cell carcinoma. *J. Cancer Res. Ther.* **2014**, *10*, 258–264. [[CrossRef](#)]
50. Guimaraes, E.; De Carli, M.; Sperandio, F.; Hanemann, J.; Pereira, A. Cyclin D1 and Ki-67 expression correlates to tumor staging in tongue squamous cell carcinoma. *Med. Oral Patol. Oral Cir. Bucal.* **2015**, *20*, e657–e663. [[CrossRef](#)]
51. Zhao, Y.; Yu, D.; Li, H.; Nie, P.; Zhu, Y.; Liu, S.; Zhu, M.; Fang, B. Cyclin D1 overexpression is associated with poor clinicopathological outcome and survival in oral squamous cell carcinoma in asian populations: Insights from a meta-analysis. *PLoS ONE* **2014**, *9*, e93210. [[CrossRef](#)]
52. Wang, L.; Liu, T.; Nishioka, M.; Aguirre, R.L.; Win, S.S.; Okada, N. Activation of ERK1/2 and cyclin D1 expression in oral tongue squamous cell carcinomas: Relationship between clinicopathological appearances and cell proliferation. *Oral Oncol.* **2006**, *42*, 625–631. [[CrossRef](#)]
53. Noorlag, R.; Van Kempen, P.M.W.; Stegeman, I.; Koole, R.; Van Es, R.J.J.; Willems, S.M. The diagnostic value of 11q13 amplification and protein expression in the detection of nodal metastasis from oral squamous cell carcinoma: A systematic review and meta-analysis. *Virchows Arch.* **2015**, *466*, 363–373. [[CrossRef](#)] [[PubMed](#)]
54. Huang, S.-F.; Cheng, S.-D.; Chuang, W.-Y.; Chen, I.-H.; Liao, C.-T.; Wang, H.-M.; Hsieh, L.-L. Cyclin D1 overexpression and poor clinical outcomes in Taiwanese oral cavity squamous cell carcinoma. *World J. Surg. Oncol.* **2012**, *10*, 40. [[CrossRef](#)] [[PubMed](#)]
55. Lam, K.Y.; Ng, I.O.L.; Yuen, A.P.W.; Kwong, R.L.W.; Wei, W. Cyclin D1 expression in oral squamous cell carcinomas: Clinicopathological relevance and correlation with p53 expression. *J. Oral Pathol. Med.* **2000**, *29*, 167–172. [[CrossRef](#)]
56. Saawarn, S.; Astekar, M.; Saawarn, N.; Dhakar, N.; Sagari, S.G. Cyclin D1 Expression and Its Correlation with Histopathological Differentiation in Oral Squamous Cell Carcinoma. *Sci. World J.* **2012**, *2012*, 978327. [[CrossRef](#)]
57. Angadi, P.V.; Krishnapillai, R. Cyclin D1 expression in oral squamous cell carcinoma and verrucous carcinoma: Correlation with histological differentiation. *Oral Surg. Oral Med. Oral Pathol. Oral Radiol. Endodontol.* **2007**, *103*, e30–e35. [[CrossRef](#)]
58. Mishra, R.; Das, B.R. Cyclin D1 expression and its possible regulation in chewing tobacco mediated oral squamous cell carcinoma progression. *Arch. Oral Biol.* **2009**, *54*, 917–923. [[CrossRef](#)] [[PubMed](#)]
59. Mallya, S.M.; Woods, M.; Pant, R. Cyclin D1 and cyclin D-dependent kinases enhance oral keratinocyte proliferation but do not block keratinocyte differentiation. *Int. J. Oncol.* **2010**, *37*, 1471–1475. [[CrossRef](#)] [[PubMed](#)]
60. Ohnishi, Y.; Watanabe, M.; Wato, M.; Tanaka, A.; Kakudo, K.; Nozaki, M. Cyclin D1 expression is correlated with cell differentiation and cell proliferation in oral squamous cell carcinomas. *Oncol. Lett.* **2014**, *7*, 1123–1127. [[CrossRef](#)]
61. Tamatani, T.; Takamaru, N.; Ohe, G.; Akita, K.; Nakagawa, T.; Miyamoto, Y. Expression of CD44, CD44v9, ABCG2, CD24, Bmi-1 and ALDH1 in stage I and II oral squamous cell carcinoma and their association with clinicopathological factors. *Oncol. Lett.* **2018**, *16*, 1133–1140. [[CrossRef](#)]
62. Shi, P.; Liu, W.; Zhou, Z.-T.; He, Q.-B.; Jiang, W.-W. Podoplanin and ABCG2: Malignant Transformation Risk Markers for Oral Lichen Planus. *Cancer Epidemiol. Biomark. Prev.* **2010**, *19*, 844–849. [[CrossRef](#)] [[PubMed](#)]
63. Feng, J.-Q.; Mi, J.-G.; Wu, L.; Ma, L.-W.; Shi, L.-J.; Yang, X.; Liu, W.; Zhang, C.-P.; Zhou, Z.-T. Expression of podoplanin and ABCG2 in oral erythroplakia correlate with oral cancer development. *Oral Oncol.* **2012**, *48*, 848–852. [[CrossRef](#)]
64. Diestra, J.E.; Scheffer, G.L.; Català, I.; Maliepaard, M.; Schellens, J.H.M.; Scheper, R.J.; Germà-Lluch, J.R.; Izquierdo, M.A. Frequent expression of the multi-drug resistance-associated protein BCRP/MXR/ABCP/ABCG2 in human tumours detected by the BXP-21 monoclonal antibody in paraffin-embedded material. *J. Pathol.* **2002**, *198*, 213–219. [[CrossRef](#)]
65. Mo, W.; Zhang, J.T. Human ABCG2: Structure, function, and its role in multidrug resistance. *Int. J. Biochem. Mol. Biol.* **2012**, *3*, 1–27.

66. Zhou, S.; Schuetz, J.D.; Bunting, K.D.; Colapietro, A.M.; Sampath, J.; Morris, J.J.; Lagutina, I.; Grosveld, G.C.; Osawa, M.; Nakauchi, H.; et al. The ABC transporter Bcrp1/ABCG2 is expressed in a wide variety of stem cells and is a molecular determinant of the side-population phenotype. *Nat. Med.* **2001**, *7*, 1028–1034. [[CrossRef](#)] [[PubMed](#)]
67. Bhatia, P.; Bernier, M.; Sanghvi, M.; Moaddel, R.; Schwarting, R.; Ramamoorthy, A.; Wainer, I.W. Breast cancer resistance protein (BCRP/ABCG2) localises to the nucleus in glioblastoma multiforme cells. *Xenobiotica* **2012**, *42*, 748–755. [[CrossRef](#)]
68. Liang, S.-C.; Yang, C.-Y.; Tseng, J.-Y.; Wang, H.-L.; Tung, C.-Y.; Liu, H.-W.; Chen, C.-Y.; Yeh, Y.-C.; Chou, T.-Y.; Yang, M.-H.; et al. ABCG2 Localizes to the Nucleus and Modulates CDH1 Expression in Lung Cancer Cells. *Neoplasia* **2015**, *17*, 265–278. [[CrossRef](#)]
69. Triaca, V.; Fico, E.; Rosso, P.; Ralli, M.; Corsi, A.; Severini, C.; Crevenna, A.; Agostinelli, E.; Rullo, E.; Riminucci, M.; et al. Pilot Investigation on p75^{ICD} Expression in Laryngeal Squamous Cell Carcinoma. *Cancers* **2022**, *14*, 2622. [[CrossRef](#)] [[PubMed](#)]
70. Yanamoto, S.; Yamada, S.-I.; Takahashi, H.; Naruse, T.; Matsushita, Y.; Ikeda, H.; Shiraishi, T.; Seki, S.; Fujita, S.; Ikeda, T.; et al. Expression of the cancer stem cell markers CD44v6 and ABCG2 in tongue cancer: Effect of neoadjuvant chemotherapy on local recurrence. *Int. J. Oncol.* **2014**, *44*, 1153–1162. [[CrossRef](#)] [[PubMed](#)]
71. Cognetti, D.M.; Weber, R.S.; Lai, S.Y. Head and neck cancer: An evolving treatment paradigm. *Cancer* **2008**, *113*, 1911–1932. [[CrossRef](#)]
72. Kalyankrishna, S.; Grandis, J.R. Epidermal growth factor receptor biology in head and neck cancer. *J. Clin. Oncol.* **2006**, *24*, 2666–2672. [[CrossRef](#)]
73. Bauml, J.M.; Vinnakota, R.; Park, Y.A.; Bates, S.E.; Fojo, T.; Aggarwal, C.; Di Stefano, J.; Knepley, C.; Limaye, S.; Mamtani, R.; et al. Cisplatin versus cetuximab with definitive concurrent radiotherapy for head and neck squamous cell carcinoma: An analysis of Veterans Health Affairs data. *Cancer* **2019**, *125*, 406–415. [[CrossRef](#)]
74. Gillison, M.L.; Trotti, A.M.; Harris, J.; Eisbruch, A.; Harari, P.M.; Adelstein, D.J.; Jordan, R.C.K.; Zhao, W.; Sturgis, E.M.; Burtness, B.; et al. Radiotherapy plus cetuximab or cisplatin in human papillomavirus-positive oropharyngeal cancer (NRG Oncology RTOG 1016): A randomised, multicentre, non-inferiority trial. *Lancet* **2019**, *393*, 40–50. [[CrossRef](#)]
75. Burdick, J.S.; Chung, E.; Tanner, G.; Sun, M.; Paciga, J.E.; Cheng, J.Q.; Washington, K.; Goldenring, J.R.; Coffey, R.J. Treatment of Ménétrier’s Disease with a Monoclonal Antibody against the Epidermal Growth Factor Receptor. *N. Engl. J. Med.* **2000**, *343*, 1697–1701. [[CrossRef](#)] [[PubMed](#)]
76. Sigismund, S.; Avanzato, D.; Lanzetti, L. Emerging functions of the EGFR in cancer. *Mol. Oncol.* **2018**, *12*, 3–20. [[CrossRef](#)]
77. Mirza, Y.; Ali, S.M.A.; Awan, M.S.; Idress, R.; Naeem, S.; Zahid, N.; Qadeer, U. Overexpression of EGFR in Oral Premalignant Lesions and OSCC and Its Impact on Survival and Recurrence. *Oncomedicine* **2018**, *3*, 28–36. [[CrossRef](#)]
78. Singla, S.; Singla, G.; Zaheer, S.; Rawat, D.S.; Mandal, A.K. Expression of p53, epidermal growth factor receptor, c-erbB2 in oral leukoplakias and oral squamous cell carcinomas. *J. Cancer Res. Ther.* **2018**, *14*, 388–393. [[CrossRef](#)]
79. Ries, J.; Vairaktaris, E.; Agaimy, A.; Bechtold, M.; Gorecki, P.; Neukam, F.W.; Nkenke, E. The relevance of EGFR overexpression for the prediction of the malignant transformation of oral leukoplakia. *Oncol. Rep.* **2013**, *30*, 1149–1156. [[CrossRef](#)]
80. Swaminathan, U.; Joshua, E.; Rao, U.K.; Ranganathan, K. Expression of p53 and Cyclin D1 in oral squamous cell carcinoma and normal mucosa: An Immunohistochemical study. *J. Oral Maxillofac. Pathol.* **2012**, *16*, 172–177. [[CrossRef](#)] [[PubMed](#)]
81. Kaur, J.; Srivastava, A.; Ralhan, R. Overexpression of p53 protein in betel- and tobacco-related human oral dysplasia and squamous-cell carcinoma in India. *Int. J. Cancer* **1994**, *58*, 340–345. [[CrossRef](#)] [[PubMed](#)]
82. Kerdpon, D.; Rich, A.M.; Reade, P.C. Expression of p53 in oral mucosal hyperplasia, dysplasia and squamous cell carcinoma. *Oral Dis.* **1997**, *3*, 86–92. [[CrossRef](#)]
83. Liu, K.; Jiang, T.; Ouyang, Y.; Shi, Y.; Zang, Y.; Li, N.; Lu, S.; Chen, D. Nuclear EGFR impairs ASPP2-p53 complex-induced apoptosis by inducing SOS1 expression in hepatocellular carcinoma. *Oncotarget* **2015**, *6*, 16507–16516. [[CrossRef](#)]
84. Ghorbanpour, M.; Shahsavari, F.; Miri, R. Expression of epidermal growth factor receptor in oral and esophageal squamous-cell carcinoma. *Dent. Res. J.* **2020**, *17*, 85. [[CrossRef](#)]
85. Costa, V.; Kowalski, L.; Coutinho-Camillo, C.; Begnami, M.; Calsavara, V.; Neves, J.; Kaminagakura, E. EGFR amplification and expression in oral squamous cell carcinoma in young adults. *Int. J. Oral Maxillofac. Surg.* **2018**, *47*, 817–823. [[CrossRef](#)] [[PubMed](#)]
86. Abbas, E.A.; Abdel-Aal, W.E.; Samy, A.A. Evaluation Of Transforming Growth Factor (Tgf-) And Epidermal Growth Factor Receptor (Egfr) Expression In Oral Squamous Cell Carcinoma. *Egypt. J. Hosp. Med.* **2002**, *7*, 168–176. [[CrossRef](#)]
87. Brands, M.T.; Smeekens, E.A.J.; Takes, R.P.; Kaanders, J.H.A.M.; Verbeek, A.L.M.; Merks, M.A.W.; Geurts, S.M.E. Time patterns of recurrence and second primary tumors in a large cohort of patients treated for oral cavity cancer. *Cancer Med.* **2019**, *8*, 5810–5819. [[CrossRef](#)]
88. Schmidt-Ullrich, R.K.; Valerie, K.; Fogleman, P.B.; Walters, J. Radiation-induced autophosphorylation of epidermal growth factor receptor in human malignant mammary and squamous epithelial cells. *Radiat. Res.* **1996**, *145*, 81–85. [[CrossRef](#)]
89. Dittmann, K.; Mayer, C.; Fehrenbacher, B.; Schaller, M.; Raju, U.; Milas, L.; Chen, D.J.; Kehlback, R.; Rodemann, H.P. Radiation-induced epidermal growth factor receptor nuclear import is linked to activation of DNA-dependent protein kinase. *J. Biol. Chem.* **2005**, *280*, 31182–31189. [[CrossRef](#)]
90. da Silva, L.A.B.; Lopes, M.L.D.S.; Sá, M.C.; Freitas, R.D.A.; Della Coletta, R.; da Silveira, E.J.D.; Miguel, M.C.D.C. Histopathologic grading and its relationship with outcome in oral tongue squamous cell carcinoma. *J. Oral Pathol. Med.* **2021**, *50*, 183–190. [[CrossRef](#)]

91. Elsheikh, S.; Green, A.R.; Aleskandarany, M.A.; Grainge, M.; Paish, C.E.; Lambros, M.B.K.; Reis-Filho, J.S.; Ellis, I.O. CCND1 amplification and cyclin D1 expression in breast cancer and their relation with proteomic subgroups and patient outcome. *Breast Cancer Res. Treat.* **2008**, *109*, 325–335. [[CrossRef](#)]
92. Zhang, Y.-Y.; Xu, Z.-N.; Wang, J.-X.; Wei, D.-M.; Pan, X.-L. G1/S-specific cyclin-D1 might be a prognostic biomarker for patients with laryngeal squamous cell carcinoma. *Asian Pac. J. Cancer Prev.* **2012**, *13*, 2133–2137. [[CrossRef](#)] [[PubMed](#)]
93. AbdulMajeed, A.A.; Dalley, A.J.; Farah, C.S. Putative cancer stem cell marker expression in oral epithelial dysplasia and squamous cell carcinoma. *J. Oral Pathol. Med.* **2013**, *42*, 755–760. [[CrossRef](#)] [[PubMed](#)]

Disclaimer/Publisher’s Note: The statements, opinions and data contained in all publications are solely those of the individual author(s) and contributor(s) and not of MDPI and/or the editor(s). MDPI and/or the editor(s) disclaim responsibility for any injury to people or property resulting from any ideas, methods, instructions or products referred to in the content.