

# Association of Atraumatic Splenic Rupture and Acute Pancreatitis: Case Report with Literature Review

---

Ljubičić, Lidija; Šeša, Vibor; Čuković-Čavka, Silvija; Romić, Ivan;  
Petrović, Igor

Source / Izvornik: **Case Reports in Surgery, 2022, 2022**

Journal article, Published version

Rad u časopisu, Objavljena verzija rada (izdavačev PDF)

<https://doi.org/10.1155/2022/8743118>

Permanent link / Trajna poveznica: <https://urn.nsk.hr/urn:nbn:hr:105:101684>

Rights / Prava: [Attribution 4.0 International](#)/[Imenovanje 4.0 međunarodna](#)

Download date / Datum preuzimanja: **2025-03-20**



Repository / Repozitorij:

[Dr Med - University of Zagreb School of Medicine  
Digital Repository](#)



## Case Report

# Association of Atraumatic Splenic Rupture and Acute Pancreatitis: Case Report with Literature Review

Lidija Ljubovic <sup>1</sup>, Vibor Sesa <sup>2</sup>, Silviya Cukovic-Cavka <sup>2,3</sup>, Ivan Romc <sup>4</sup>,  
and Igor Petrovic <sup>3,4</sup>

<sup>1</sup>Department for Respiratory Diseases Jordanovac, University Hospital Centre Zagreb, Zagreb, Croatia

<sup>2</sup>Department of Gastroenterology, University Hospital Centre Zagreb, Zagreb, Croatia

<sup>3</sup>School of Medicine, University of Zagreb, Zagreb, Croatia

<sup>4</sup>Department of Surgery, University Hospital Centre Zagreb, Zagreb, Croatia

Correspondence should be addressed to Lidija Ljubovic; [ljubovic.lidia@gmail.com](mailto:ljubovic.lidia@gmail.com)

Received 18 November 2021; Accepted 29 January 2022; Published 14 February 2022

Academic Editor: Neil Donald Merrett

Copyright © 2022 Lidija Ljubovic et al. This is an open access article distributed under the Creative Commons Attribution License, which permits unrestricted use, distribution, and reproduction in any medium, provided the original work is properly cited.

Atraumatic splenic rupture is an uncommon complication of acute pancreatitis. This article presents a case of a 35-year-old patient presenting with acute pancreatitis who subsequently developed a splenic vein thrombosis and splenic rupture requiring a laparotomy and splenectomy. This rare but life-threatening complication requires prompt recognition and management in patients with pancreatitis who develop sudden hemodynamic instability.

## 1. Introduction

Atraumatic splenic rupture (ASR) is a rare clinical disorder that can develop in a diseased spleen. A literature review by Renzulli et al. found neoplasia (30.3%) as the most frequently reported pathology in ASR followed by infectious (27.3%), inflammatory, and non-infectious (20.0%) causes [1]. When it comes to infections, malaria represents the single major cause of ASR worldwide [2]. Splenic rupture is also an infrequent but life-threatening complication of severe *Babesia microti* infection. Babesiosis is transmitted mainly through bites from infected *Ixodes scapularis* ticks, and the incidence of tick-borne diseases in the US is increasing. In a systematic review published in 2020, Dumic et al. described the clinical features, laboratory findings, and the management of patients with splenic complications during the acute infection with *Babesia microti* [3]. Spontaneous rupture of the spleen, secondary to infectious mononucleosis (caused by the Epstein-Barr virus), is also rare. Still, it is the most frequent cause of death in infectious mononucleosis [4]. On the contrary, the term “idiopathic” ASR suggests rupture of

normal-appearing spleen without predisposing factors [2]. The anatomical proximity of the pancreatic tail and the splenic hilum makes the spleen susceptible to inflammatory processes involving the pancreas. The pathophysiological mechanisms leading to spleen lesions in acute pancreatitis are not fully known. However, several theories have been proposed, such as direct spleen erosion caused by pancreatic pseudocysts, pancreatic enzyme extravasation, perisplenic adhesions due to recurrent inflammation of the pancreas, and spleen congestion following splenic vein thrombosis [5]. Splenic rupture is more often described as a complication of chronic pancreatitis, but the number of ruptures in the setting of acute pancreatitis is growing. Other possible splenic complications of pancreatitis include arterial pseudoaneurysm, perisplenic/intrasplenic pancreatic pseudocyst, infarction, splenic subcapsular infection, hematoma, and necrosis [6]. According to the available literature, the exact incidence and epidemiology of these events are not known, but as stated in one systematic review, about 10% of atraumatic ruptures of the spleen are associated with inflammatory processes of the pancreas [1]. We report a case of a middle-

aged patient with acute pancreatitis and splenic vein thrombosis complicated by splenic rupture.

*1.1. Ethical Consideration.* There is no ethical approval at our Institution for case reports.

## 2. Case Report

A 35-year-old man was admitted to the emergency department and presented with symptoms typical for acute pancreatitis: pain in the upper abdomen radiating to both rib arches accompanied by vomiting of four hours. The patient reported occasional alcoholic abuse, including alcohol and fatty meal consumption, before the onset of symptoms. He did not use any drug regularly and had no positive medical history of any specific disease. During the initial physical examination, the patient was hemodynamically and respiratory stable (150/90 mmHg, pulse 84/min, and  $\text{spO}_2$  98%). There were no pathologic findings except mild epigastric tenderness without rebound or guarding. Laboratory exams showed elevated haemoglobin (178 g/L), leukocytosis with neutrophilia ( $27.2 \times 10^9/\text{L}$ , 79% neutrophils), hyperglycaemia (12.3 mmol/L), high levels of pancreatic enzymes (amylase 3156 U/L and lipase 5819 U/L), and a mild liver lesion (bilirubin 40  $\mu\text{mol/L}$ , alkaline phosphatase 109 U/L, gamma-glutamyl transferase 300 U/L, and alanine aminotransferase 68 U/L). Despite significant inflammatory response in pancreatitis, the initial serum level of C-reactive protein was normal. Abdominal ultrasound described cholecystolithiasis without cholecystitis. The patient was hospitalised and treated conservatively with crystalloid infusions, restriction of oral intake, and analgetic therapy. During the next day, additional laboratory evaluation was performed, which showed the normalisation of the haemoglobin value (163 g/L), a decrease in leukocytes ( $16.6 \times 10^9/\text{L}$ ), and serum calcium value (1.92 mmol/L) with normal cholesterol and triglyceride level, but an increase in CRP (69.6 mg/L) and glycaemia (23 mmol/L). On the third day, a clinical deterioration was noted as the patient complained of light-headedness, sweating, and generalised malaise. He was hypotensive at a blood pressure of 90/70 mmHg and tachycardic at a heart rate of 150 beats/min. Due to clinical instability, he was transferred to the intensive care unit (ICU). The abdominal ultrasonography described free fluid in the peritoneal cavity and suspected splenic hematoma. As shown in Figure 1, the abdominal computed tomography (CT) revealed a splenic rupture with perisplenic hematoma up to 5 cm wide, intraperitoneal haemorrhagic content, edematous parenchyma of the pancreas with peripancreatic collections, and gallbladder stones. Partial portal vein thrombosis and superior mesenteric vein with complete splenic vein thrombosis have also been described.

The patient underwent an urgent laparotomy, which showed extensive hemoperitoneum due to the rupture of the splenic parenchyma, splenic vein thrombosis, and pancreas necrosis with only a small area of vital tissue along with the descending duodenum. Evacuation of the hematoma, splenectomy, distal pancreatectomy, and cholecystectomy

were performed. A drain was placed in the area of the head of the pancreas. Histopathological examination of tissues revealed splenic parenchyma impregnated with haemorrhagic contents and almost complete necrosis of the resected pancreatic parenchyma. The patient was postoperatively transferred to an ICU. He was treated with fluid resuscitation, blood transfusions, and antibiotic administration. Parenteral nutrition was initiated, and a pneumococcal vaccine was given. Due to the persistently high values of CRP, abdominal distension, and CT showing dilated small bowel loops with the progression of the pancreatic head necrosis, reoperation was performed on the 8th postoperative day, and it revealed dilated small bowel loops and necrotic collection in the area of the pancreatic head. A complete adhesiolysis was done with necrosectomy in the pancreatic head area with a sump drain left in place. Postoperative monitoring of drain fluid amylase (DFA) levels revealed levels  $>16\,000$  U/L, which, in addition to MSCT findings, suggested the existence of postoperative pancreatic fistula (POPF), and we treated the patient with octreotide, administered subcutaneously in a dose of 200  $\mu\text{g/day}$ .

A chest drainage tube was also inserted due to pleural effusion. Postoperatively, a significant decrease in inflammatory markers was noted, and orderly, peristalsis was established as well as the oral intake. The wound healed by primary intention.

A control computed tomography scan of the abdomen showed resolution of the thrombi within the lumen of the portal vein. Due to the development of secondary diabetes, an endocrinologist was consulted, and insulin therapy started. The further postoperative course was uneventful, and the patient was discharged in stable condition.

Nineteen days after being discharged, he required readmission due to abdominal pain and fever that started two days earlier. Laboratory exams showed leukocytosis ( $13.8 \times 10^9/\text{L}$ ) with C-reactive protein 151.8 mg/L and elevated amylase levels in urine. MSCT revealed multilocular collection characteristics of abscesses that were indistinctly separable from the duodenum's distal segment and required CT-guided percutaneous drainage. The drained fluid was infected with *Pseudomonas aeruginosa* isolated, and antibiotic therapy with colistin was initiated. The patient was discharged with a drain left in place for the next six months when the complete cessation of secretion was noted, and the drain was removed. At one-year follow-up, the patient is free of symptoms.

## 3. Literature Review

A literature search of the PubMed/MEDLINE/Google Scholar (January 2010 to April 2021) databases was conducted. We found 22 published articles dealing with the subject. Table 1 summarises cases found in the literature. The mean age was 44.0 years, and most were men (71%). Out of 24 cases, 20 patients (80%) presented with acute pancreatitis and remain presented with chronic pancreatitis. Alcohol was the aetiology in 17 (71%) of cases. Other causes included corticosteroid therapy, hyperlipidemia, and Crohn's disease (CD), although the latter is not entirely clarified because

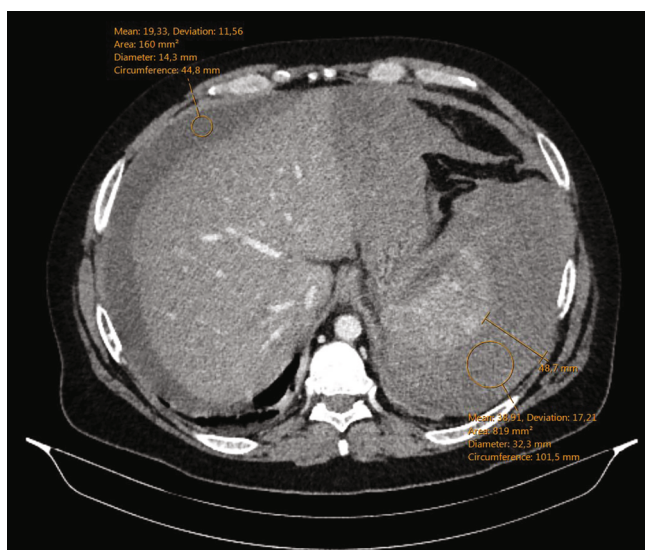

FIGURE 1: Perisplenic hematoma up to 5 cm wide with intraperitoneal haemorrhagic content in perihepatic and gastrohepatic space.

TABLE 1: Summary of reported cases.

| Age/<br>gender | Type of<br>pancreatitis | Etiology             | SVT* | Splenic<br>rupture | Treatment    | Outcome                    | Study            | Year      |
|----------------|-------------------------|----------------------|------|--------------------|--------------|----------------------------|------------------|-----------|
| 35/M           | Acute                   | Unknown              | No   | Yes                | Surgical     | Recovery                   | Gandhi et al.    | 2010 [11] |
| 37/M           | Acute                   | Crohn's disease      | Yes  | Yes                | Conservative | Recovery                   | Mujtaba et al.   | 2011 [12] |
| 45/M           | Acutisation             | Alcohol              | No   | Yes                | Surgical     | Recovery                   | Jha et al.       | 2011 [13] |
| 47/M           | Acutisation             | Alcohol              | No   | Yes                | Surgical     | Recovery                   | Patil et al.     | 2011 [14] |
| 23/F           | Acute                   | Alcohol              | Yes  | Yes                | Surgical     | Recovery                   | Patil et al.     | 2011 [14] |
| 45/F           | Acute                   | Idiopathic           | No   | No                 | Conservative | Recovery                   | Patil et al.     | 2011 [14] |
| 47/F           | Acute                   | Alcohol              | No   | No                 | Conservative | Recovery after<br>drainage | Lee et al.       | 2012 [15] |
| 38/F           | Acute                   | Alcohol              | No   | Yes                | Surgical     | Recovery                   | Cengiz et al.    | 2013 [16] |
| 55/M           | Chronic                 | Unknown              | Yes  | No                 | Conservative | In recovery                | Sawrey et al.    | 2013 [17] |
| 45/M           | Acute                   | Alcohol              | No   | Yes                | Surgical     | Death                      | Debnath et al.   | 2014 [18] |
| 65/F           | Acute                   | Hypertriglyceridemia | Yes  | No                 | Conservative | Recovery                   | Gündüz et al.    | 2015 [19] |
| 25/M           | Chronic                 | Alcohol              | No   | Yes                | Surgical     | Recovery                   | Sharada et al.   | 2015 [20] |
| 30/M           | Acute                   | Alcohol              | Yes  | Yes                | Surgical     | Recovery after<br>drainage | Hernani et al.   | 2015 [21] |
| 29/M           | Chronic                 | Alcohol              | No   | Yes                | Surgical     | Recovery                   | Moori et al.     | 2016 [22] |
| 59/M           | Acute                   | Alcohol              | Yes  | Yes                | Surgical     | Recovery                   | Zhou et al.      | 2016 [23] |
| 48/M           | Acutisation             | Alcohol              | No   | Yes                | Conservative | Recovery                   | Sanchez et al.   | 2017 [24] |
| 63/M           | Acute                   | Alcohol              | No   | Yes                | Surgical     | Recovery                   | Fenando et al.   | 2019 [25] |
| 60/M           | Acutisation             | Alcohol              | No   | Yes                | Surgical     | Recovery                   | Balanis et al.   | 2019 [26] |
| 39/M           | Acute                   | Alcohol              | No   | Yes                | Conservative | Recovery                   | Zarrin et al.    | 2019 [27] |
| 49/F           | Acutisation             | Idiopathic           | Yes  | Yes                | Surgical     | Recovery                   | Jain et al.      | 2019 [5]  |
| 40/M           | Acute                   | Alcohol              | No   | No                 | Surgical     | Recovery                   | Mukherjee et al. | 2020 [28] |
| 43/M           | Chronic                 | Alcohol              | No   | Yes                | Conservative | Recovery                   | Hasegawa et al.  | 2020 [29] |
| 26/M           | Acute                   | Alcohol              | No   | Yes                | Surgical     | Recovery                   | Navarro et al.   | 2021 [30] |
| 63/F           | Acute                   | Steroid-induced      | No   | Yes                | Surgical     | Recovery                   | Nadaraja et al.  | 2021 [8]  |

\*SVT: splenic vein thrombosis.

the patient had CD involving only the distal colon. In the remaining 4 cases, the cause of pancreatitis was unknown. All the patients suffered from more or less abdominal pain,

and four patients had Kehr's sign (acute pain at the tip of the shoulder due to the presence of blood or other irritants in the peritoneal cavity). More than half of the rupture cases

(84%) were managed by laparotomy with or without splenectomy. Eight cases were treated conservatively. Splenic vein thrombosis was noted in seven patients. Left pleural effusion was described in three patients. Effusions related to structures lying beneath the hemidiaphragm are less frequently seen but well documented. However, its frequency is not well known in the absence of data.

#### 4. Discussion

Spontaneous splenic haemorrhage is rare yet an important complication of pancreatitis. The spleen is a highly vascularised organ that can, in the case of haemorrhage, result in significant blood loss either from the parenchyma or the arteries and veins that supply the spleen. The exact incidence and epidemiology have not been clearly defined in the literature, but splenic complications in chronic pancreatitis tend to favour men [7]. In most cases, alcohol use, gallstones, and hypertriglyceridemia cause acute pancreatitis. It can also be drug-induced or may occur postprocedural. The rate of occurrence of each aetiology of acute pancreatitis varies across geographic regions. In a literature review published in 2020, Jain et al. described 28 cases of pancreatitis with splenic complications. The majority of the patients were men, and the most common aetiology was alcohol consumption, as in our case.

Complications of chronic pancreatitis mainly include the development of subcapsular hematoma, splenic pseudocyst, and rupture of the spleen and in acute pancreatitis splenic infarction and bleeding within the spleen parenchyma [8]. The average onset of these events is two years from diagnosis [9]. The leading cause of these complications is the close anatomical relationship between the tail of the pancreas and the hilus of the spleen. The splenic artery and vein together with the tail of the pancreas enter the hilus of the spleen. Direct communication facilitates the development of splenic hematomas, abscesses, and pseudocysts. Direct extravasation of pancreatic enzymes, splenic vein thrombosis, and consequent splenic congestion are some of the proposed pathophysiological mechanisms leading to these complications [5, 6]. Unfortunately, in most of the presented cases, the initial prognostic factors of pancreatitis severity were not determined as a possible additional risk factor for the development of splenic complications. The clinical presentation is often nonspecific except for the spleen rupture that most often manifests itself in the form of progressive pain below the left costal arch with or without radiation to the left shoulder (Kehr's sign), fever, and palpable mass under the left costal arch on physical examination. The common symptoms in this study were abdominal pain in the left hypochondrium associated with nausea and vomiting. Our patient presented with signs of hemorrhagic shock. He also had a left pleural effusion, a significant indicator of splenic complications [10].

The MSCT scan is the diagnostic modality of choice in patients with suspected splenic complications. It may show disruption in the normal splenic parenchyma, surrounding hematoma, intraparenchymal hematoma, and free intra-abdominal blood and also evaluates and categorises splenic

injuries according to the American Association for the Surgery of Trauma (AAST) scale [2]. A contrast-enhanced CT scan should be obtained to determine the density difference between the splenic parenchyma and hematoma. Although splenectomy was the traditional management of spontaneous splenic rupture, numerous recent reports have documented positive outcomes with nonoperative management, so this treatment modality is increasingly evolving. Nonoperative management can be successful in hemodynamically stable patients, and in most cases reported, arterial embolisation and percutaneous drainage were effective for treatment. Hasegawa et al. recently reported a case in which they used EUS-guided drainage to successfully treat splenic rupture caused by a pancreatic pseudocyst. The most important precondition for successful selective nonoperative management is adequate patient selection.

#### 5. Conclusion

Atraumatic splenic rupture is a rare complication of pancreatitis. Previously, it was more often described as a complication of chronic pancreatitis. However, the number of described ruptures in the setting of acute pancreatitis has been growing, and our data supported this finding. A computed tomography scan is the diagnostic modality of choice. Treatment predominantly depends on the patient's hemodynamic stability and clinical assessment. The hemodynamically unstable patient with splenic rupture or haemoperitoneum will require emergency laparotomy and splenectomy or distal pancreatectomy. In hemodynamically stable patients, splenic artery embolisation, percutaneous collection drainage, and conservative approach can be considered. It is important to emphasise the importance of an early suspicion of atraumatic splenic rupture as a complication of pancreatitis because of its rarity and fatal consequences if not recognised on time.

#### Abbreviations

|       |   |
|-------|---|
| CRP:  | C-reactive protein                              |
| ICU:  | Intensive care unit                             |
| CT:   | Computed tomography                             |
| DFA:  | Drain fluid amylase                             |
| POPF: | Postoperative pancreatic fistula                |
| CD:   | Crohn's disease                                 |
| AAST: | American Association for the Surgery of Trauma. |

#### Data Availability

Clinical data were obtained by reviewing medical records.

#### Consent

Patient consent was obtained.

#### Conflicts of Interest

The authors declare that there are no conflicts of interest regarding the publication of this paper.



## References

- [1] P. Renzulli, A. Hostettler, A. M. Schoepfer, B. Gloor, and D. Candinas, "Systematic review of atraumatic splenic rupture," *The British Journal of Surgery*, vol. 96, no. 10, pp. 1114–1121, 2009.
- [2] M. Tonolini, A. M. Ierardi, and G. Carrafiello, "Atraumatic splenic rupture, an underrated cause of acute abdomen," *Insights Into Imaging*, vol. 7, no. 4, pp. 641–646, 2016.
- [3] I. Dunic, C. Madrid, L. Rueda Prada, C. W. Nordstrom, P. T. Taweesedt, and P. Ramanan, "Splenic complications of Babesia microti infection in humans: a systematic review," *Journal of Infectious Diseases and Medical Microbiolog.*, vol. 2020, article 6934149, 2020.
- [4] A. C. Won and A. Ethell, "Spontaneous splenic rupture resulted from infectious mononucleosis," *International Journal of Surgery Case Reports*, vol. 3, no. 3, pp. 97–99, 2012.
- [5] D. Jain, B. Lee, and M. Rajala, "Atraumatic splenic hemorrhage as a rare complication of pancreatitis: case report and literature review," *Clinical Endoscopy*, vol. 53, no. 3, pp. 311–320, 2020.
- [6] E. K. Fishman, P. Soyer, D. F. Bliss, D. A. Bluemke, and N. Devine, "Splenic involvement in pancreatitis: spectrum of CT findings," *American Journal of Roentgenology*, vol. 164, no. 3, pp. 631–635, 1995.
- [7] K. J. Mortelé, P. J. Mergo, H. M. Taylor, M. D. Ernst, and P. R. Ros, "Splenic and perisplenic involvement in acute pancreatitis: determination of prevalence and morphologic helical CT features," *Journal of Computer Assisted Tomography*, vol. 25, no. 1, pp. 50–54, 2001.
- [8] R. Nadaraja, Z. Yahya, K. Mori, and A. Aly, "Atraumatic splenic rupture in patient with acute pancreatitis," *BML Case Reports*, vol. 14, no. 3, article e238559, 2021.
- [9] D. Malka, P. Hammel, P. Lévy et al., "Splenic complications in chronic pancreatitis: prevalence and risk factors in a medical-surgical series of 500 patients," *The British Journal of Surgery*, vol. 85, no. 12, pp. 1645–1649, 1998.
- [10] P. R. Koehler and R. Jones, "Association of left-sided pleural effusions and splenic hematomas," *AJR. American Journal of Roentgenology*, vol. 135, no. 4, pp. 851–853, 1980.
- [11] V. Gandhi, S. Philip, A. Maydeo, and N. Doctor, "Ruptured subcapsular giant haematoma of the spleen—a rare complication of acute pancreatitis," *Tropical Gastroenterology*, vol. 31, no. 2, pp. 123–124, 2010.
- [12] G. Mujtaba, J. Josmi, M. Arya, and S. Anand, "Spontaneous splenic rupture: a rare complication of acute pancreatitis in a patient with Crohn's disease," *Case Reports in Gastroenterology*, vol. 5, no. 1, pp. 179–182, 2011.
- [13] A. K. Jha, R. Pokharna, S. Nijhawan et al., "Atraumatic rupture of spleen," *Tropical Gastroenterology*, vol. 32, no. 3, pp. 238–240, 2011.
- [14] P. V. Patil, A. Khalil, and M. A. Thaha, "Splenic parenchymal complications in pancreatitis," *Journal of the Pancreas: JOP*, vol. 12, no. 3, pp. 287–291, 2011.
- [15] H. N. Lee, T. H. Lee, K. H. Ryu et al., "A case of splenic pseudocyst complicated by acute pancreatitis," *The Korean Journal of Gastroenterology*, vol. 59, no. 2, pp. 193–196, 2012.
- [16] F. Cengiz, S. Yakan, and İ. Enver, "A rare cause of acute abdomen: splenic hematoma and rupture resulting from pancreatitis," *Turkish Journal of Surgery/Ulusal Cerrahi Dergisi*, vol. 29, no. 2, pp. 81–83, 2013.
- [17] M. Sawrey and R. G. Hughes, "An interesting cause of collapse in a patient with chronic pancreatitis," *BML Case Reports*, vol. 2013, no. may21 1, article bcr2013009168, 2013.
- [18] J. Debnath, S. Sonkar, V. Sharma, S. Chatterjee, V. Srivastava, and S. P. Khanna, "Spontaneous rupture of spleen masquerading as acute pancreatitis," *The American Journal of Emergency Medicine*, vol. 32, no. 4, p. 394, 2014.
- [19] E. Gunduz, R. Dursun, M. İçer, Y. Zengin, and C. Güloğlu, "Acute pancreatitis and splenic vein thrombosis due to hypertriglyceridemia," *Case Reports in Gastrointestinal Medicine*, vol. 2015, 3 pages, 2015.
- [20] S. Sharada, S. Olakkengil, and A. P. Rozario, "Occult splenic rupture in a case of chronic calcific pancreatitis with a brief review of literature," *International Journal of Surgery Case Reports*, vol. 14, pp. 95–97, 2015.
- [21] B. L. Hernani, P. C. Silva, R. T. Nishio, H. C. Mateus, J. C. Assef, and T. De Campos, "Acute pancreatitis complicated with splenic rupture: a case report," *World Journal of Gastrointestinal Surgery*, vol. 7, no. 9, pp. 219–222, 2015.
- [22] P. Moori, E. J. Nevins, T. Wright, C. Bromley, and Y. Rado, "A case of a chronic pancreatic pseudocyst causing atraumatic splenic rupture without evidence of acute pancreatitis," *Case Reports in Surgery*, vol. 2016, 2192944 pages, 2016.
- [23] Q. Zhou, C. Shah, J. M. Arthus, H. Vingan, and J. Agola, "Atraumatic splenic rupture precipitated by splenic vein thrombosis," *Radiology Case Reports*, vol. 11, no. 2, pp. 86–89, 2016.
- [24] E. Moya Sánchez and B. A. Medina, "Atraumatic splenic rupture as a complication of acute exacerbation of chronic pancreatitis, an unusual disease," *Revista Española de Enfermedades Digestivas*, vol. 109, no. 6, pp. 477–478, 2017.
- [25] A. Fenando, S. Tatineni, F. I. Raziq, and A. Alratroot, "Subcapsular haematoma of the spleen complicating acute pancreatitis," *BMJ Case Reports*, vol. 12, no. 9, article e231716, 2019.
- [26] T. Balanis, S. Lamwers, and B. Sanner, "Bauchschmerzen und Zeichen einer akuten Pankreatitis bei einem 60-jährigen Patienten," *Internist*, vol. 60, no. 9, pp. 982–986, 2019.
- [27] A. Zarrin, V. Choksi, S. Sorathia, F. Kasmin, and S. Priyadarshni, "3033 Acute pancreatitis complicated by pancreatic pseudocyst and splenic hematoma, management considerations," *The American Journal of Gastroenterology*, vol. 114, no. 1, p. S1638, 2019.
- [28] A. Mukherjee, R. Ghosh, and S. Velpari, "Splenic subcapsular hematoma complicating a case of pancreatitis," *Cureus*, vol. 12, no. 7, 2020.
- [29] N. Hasegawa, Y. Ito, M. Yamaura et al., "Splenic rupture caused by pancreatic pseudocyst successfully treated by endoscopic ultrasound-guided drainage," *Clinical Journal of Gastroenterology*, vol. 13, no. 5, pp. 981–984, 2020.
- [30] F. Navarro, L. Leiva, and E. Norero, "Acute abdomen due to pancreatic pseudocyst with splenic extension and rupture," *Journal of Surgical Case Reports*, vol. 2021, no. 4, article rjab071, 2021.